



SNS COLLEGE OF ALLIED HEALTH SCIENCES
SNS Kalvi Nagar, Coimbatore - 35
Affiliated to Dr MGR Medical University, Chennai



**DEPARTMENT : OPERATION THEATRE AND
ANAESTHESIA TECHNOLOGY**

COURSE NAME : ANATOMY

UNIT : AIRWAY

TOPICS : TRACHEA, BRONCHIAL TREE



RESPIRATORY SYSTEM







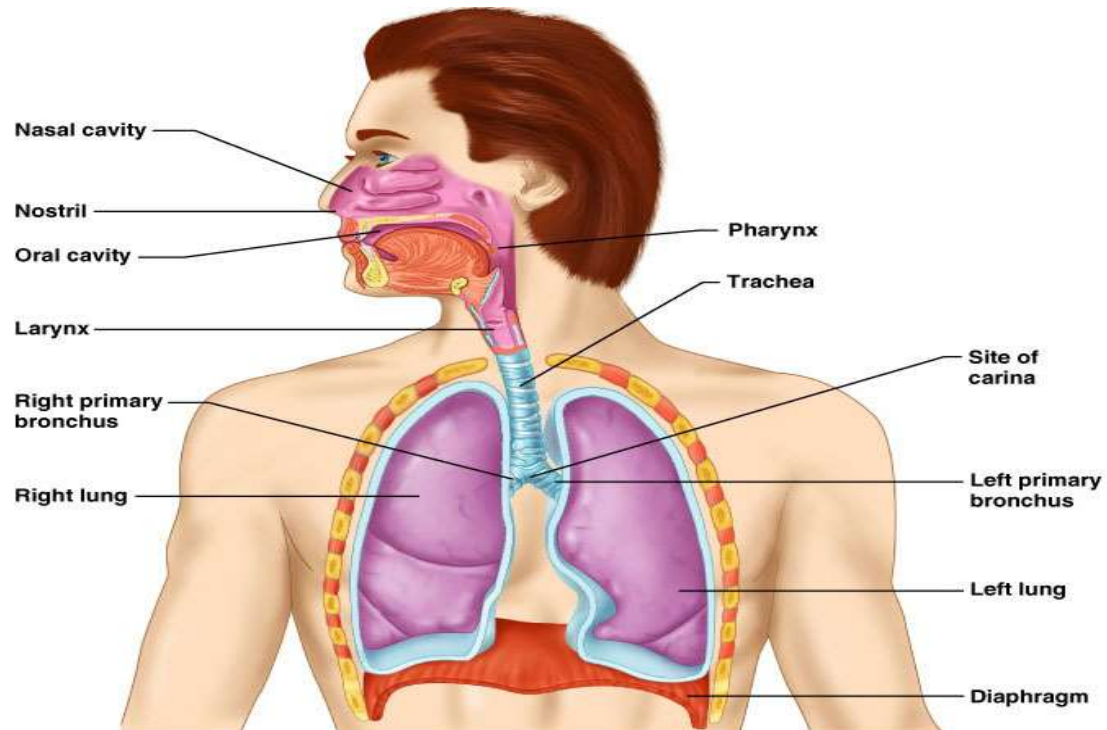

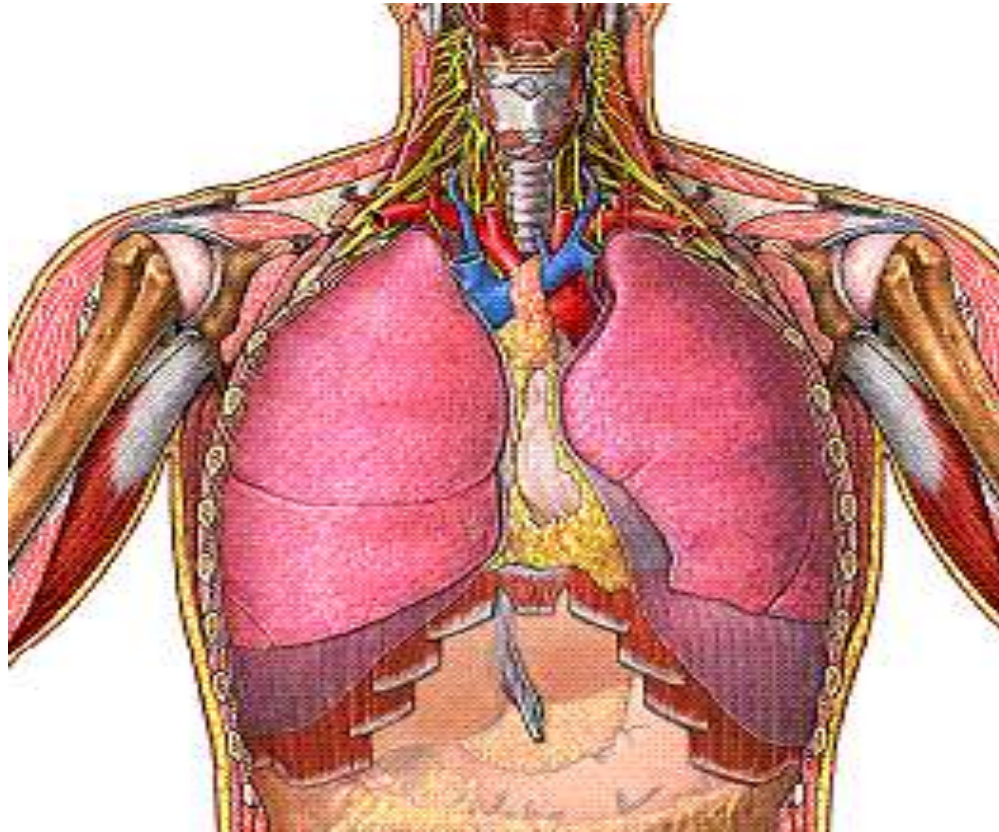

- It is the system, consisting of tubes and is responsible for the exchange of gases in Humans by filtering incoming air and transporting it into the microscopic alveoli where gases are exchanged
- Your respiratory system provides the energy needed by cells of the body to function according to their designated tasks.





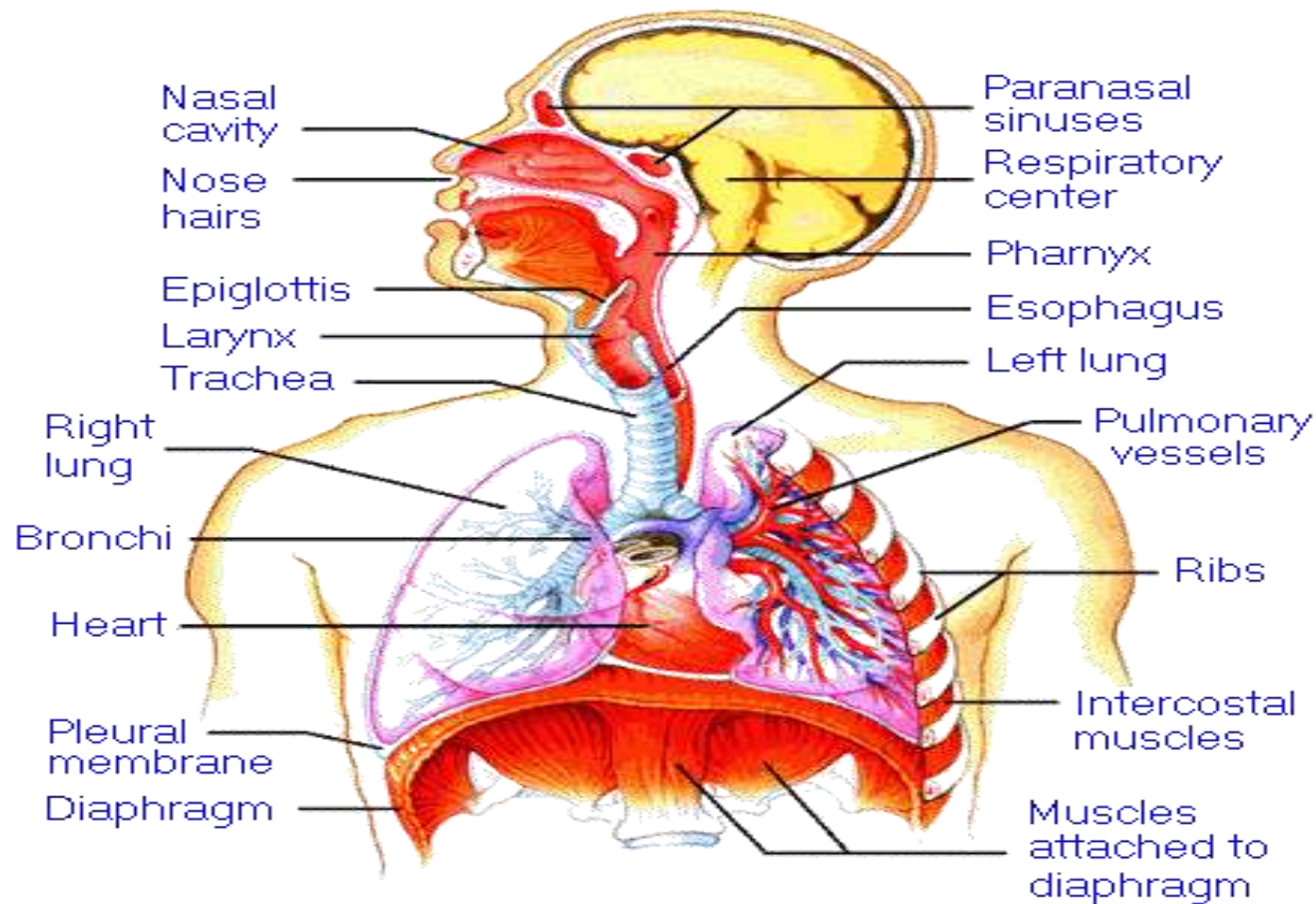

The organs of the
“Respiratory Tract”
can be divided into two groups
“STRUCTURALLY”

The Upper Respiratory Tract

- * Nose
- * Nasal cavity
- * Sinuses
- * Pharynx

The Lower Respiratory Tract

- * Larynx
- * Trachea
- * Bronchial Tree
- * Lungs





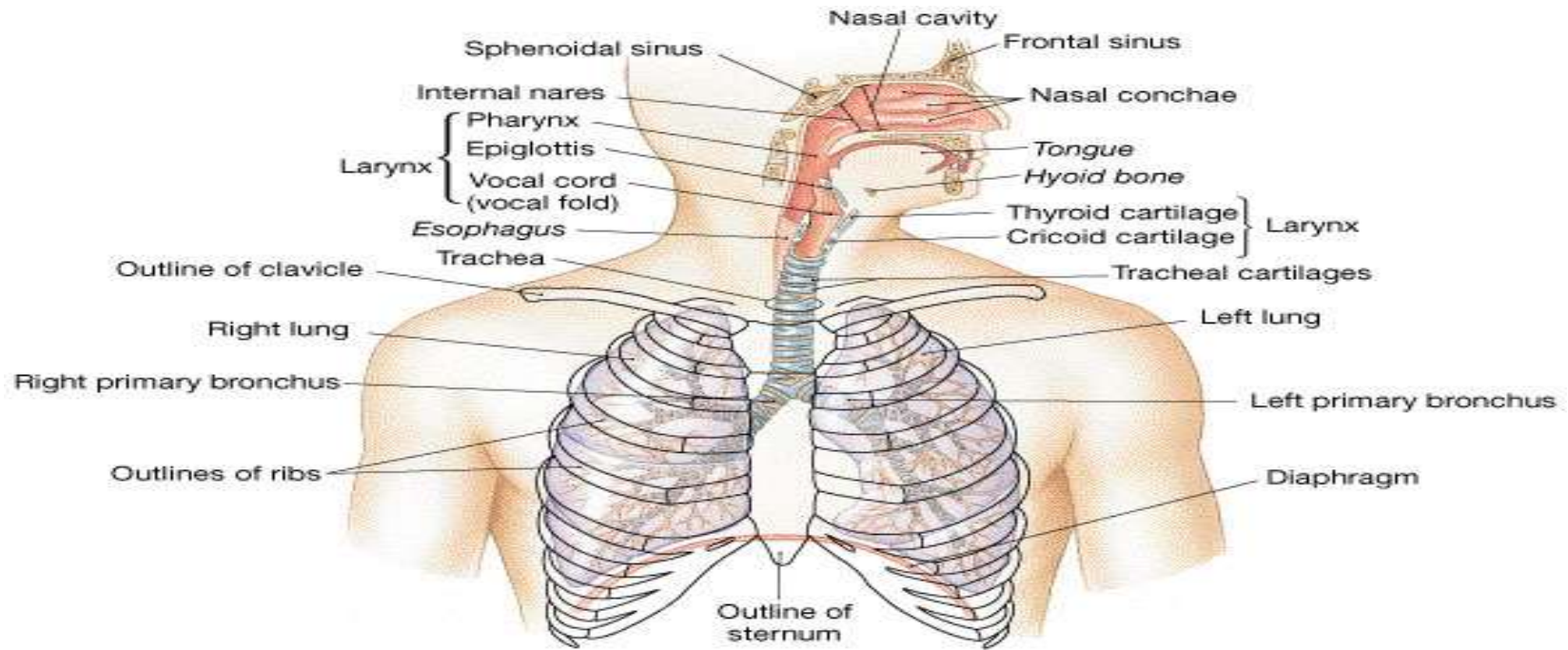

The organs of the
“Respiratory Tract”
can be divided into two groups
“FUNCTIONALLY”



The Conducting Portion

- system of interconnecting cavities and tubes that conduct air into the lungs

- * Nose
- * Pharynx
- * Larynx
- * Trachea
- * Bronchi

The Respiratory Portion

- system where the exchange of respiratory gases occurs

- * Respiratory bronchioles
- * Alveolar Ducts
- * Alveoli





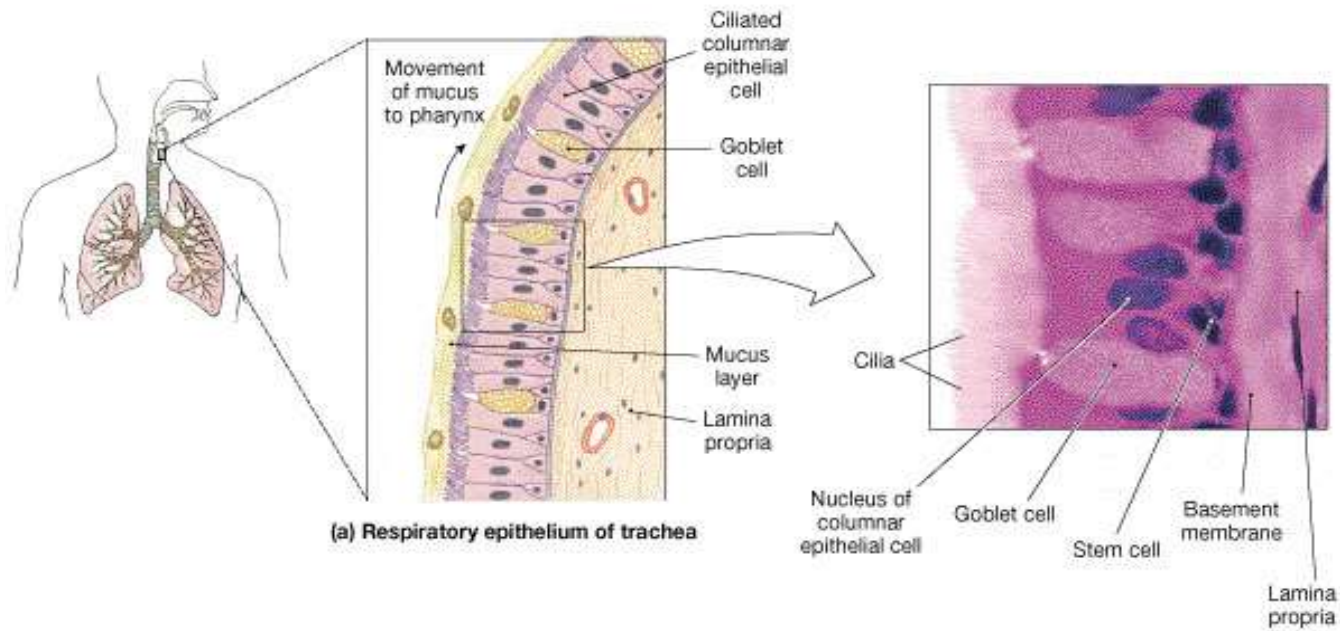

I. NOSE

- A. Nasal Cavity
- B. Paranasal Sinuses

II. PHARYNX

III. LARYNX

- A. Epiglottis
- B. Vocal Cords



IV. TRACHEA

v. BRONCHI

A. Bronchial Tree

VI. LUNGS

A. Lobes of the Lungs

B. Pleural Cavities

C. Alveoli





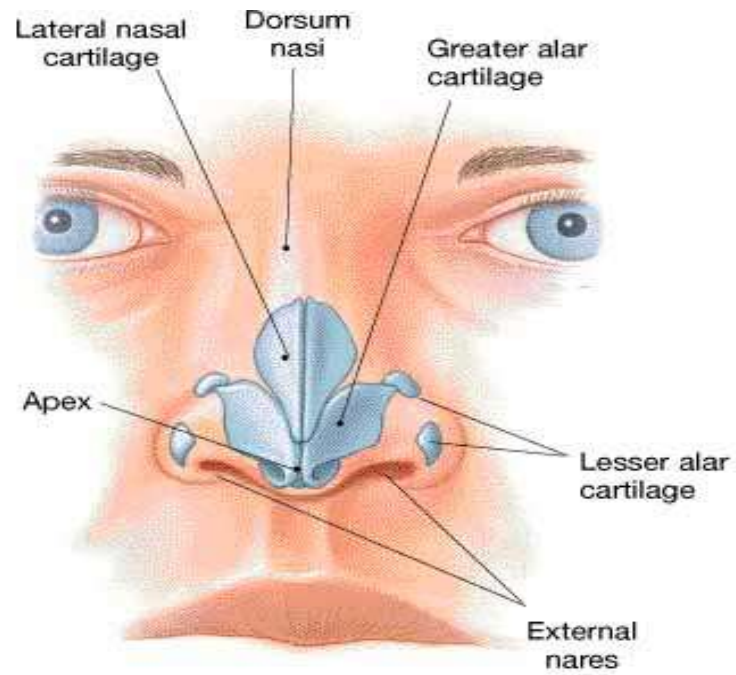

(a) Anterior view



THE NOSE



- * It provides an entrance for air in which air is filtered by coarse hairs inside the nostrils.
- * It has 2 portions : the external and internal
- * The external portion is supported by a framework of bone and cartilage covered with skin and lined with mucous membrane.
- * The internal portion is a large cavity in the skull, merging with the external nose anteriorly and communicating with the throat posteriorly.

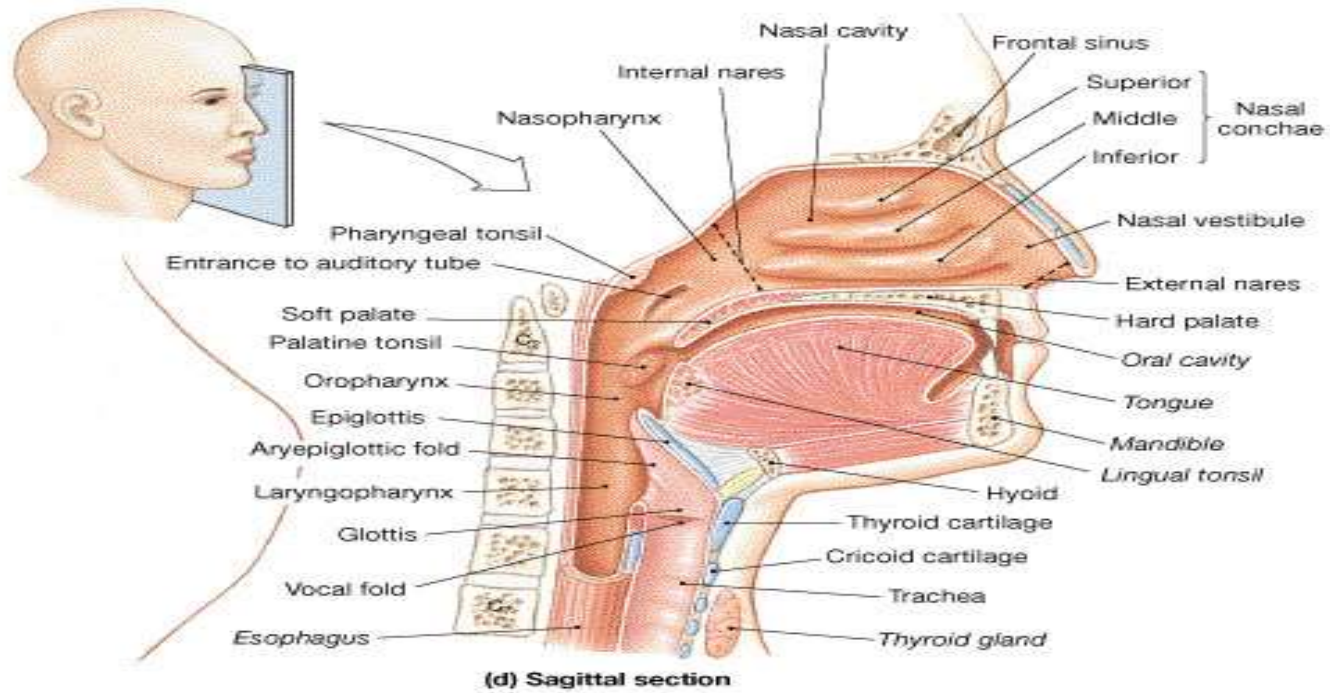

The Nasal Cavity



- * Interior area of the nose; lined with a sticky mucous membrane and contains tiny, surface hairs, cilia. divided medially by the nasal septum.
- * Nasal conchae divide the cavity into passageways that are lined with mucous membrane, and help increase the surface area available to warm and filter incoming air.
- Particles trapped in the mucus are carried to the pharynx by ciliary action, swallowed, and carried to the stomach where gastric juice destroys any microorganisms in the mucus.





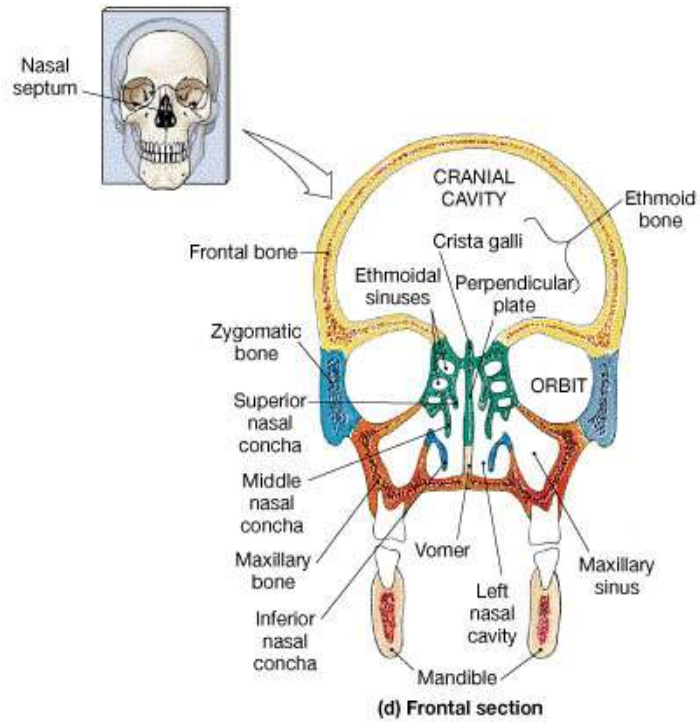



Paranasal Sinuses



- * Sinuses are air-filled spaces within the maxillary, frontal, ethmoid, and sphenoid bones of the skull.
- * These spaces open to the nasal cavity and are lined with mucus membrane that is continuous with that lining the nasal cavity.
- * The sinuses reduce the weight of the skull and serve as a resonant chamber to affect the quality of the voice.





THE PHARYNX

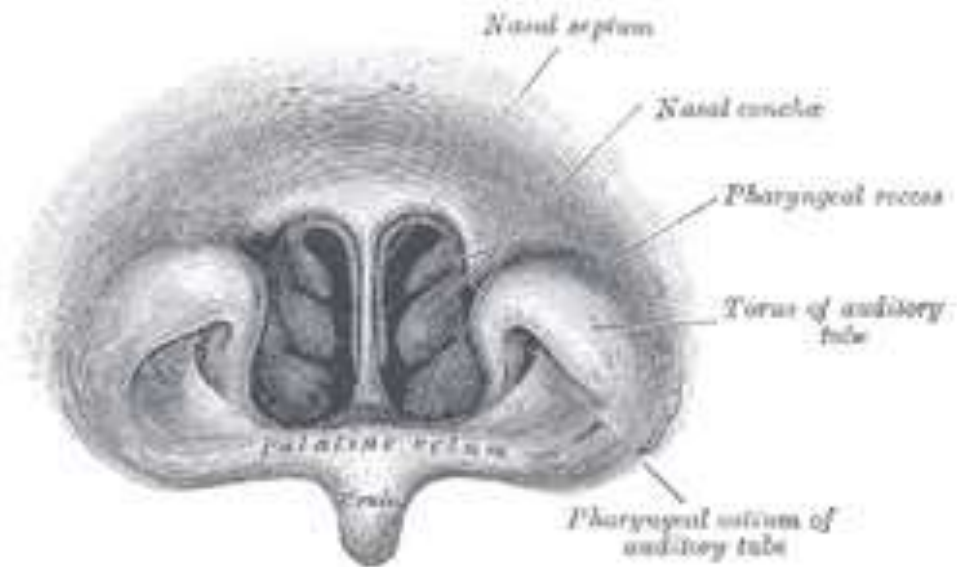

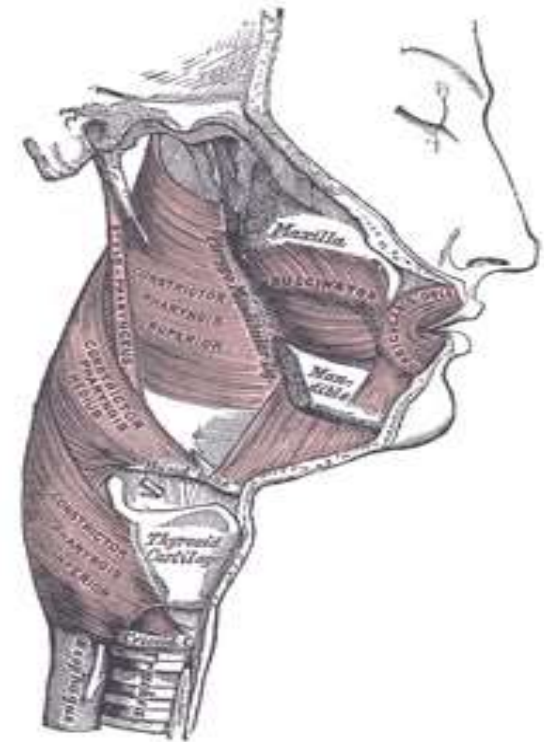

THE PHARYNX



- * The “throat” is a funnel shaped tube that lies posterior to the nasal cavity, oral cavity and larynx; and anteriorly to the cervical vertebra.
- * It is composed of:
 - Nasopharynx – uppermost portion
 - Oropharynx – middle portion
 - Laryngopharynx – lowermost portion
- * It is a common passageway for air and food and it provides a resonating chamber for speech sounds



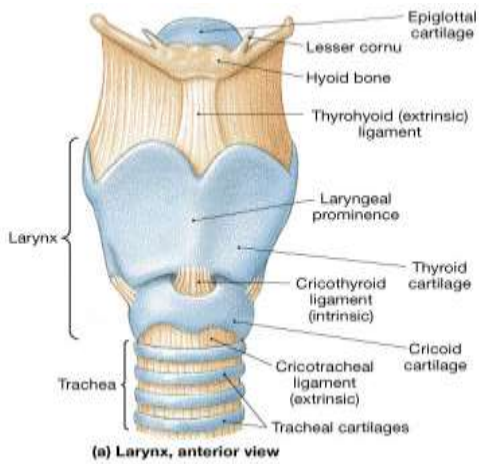

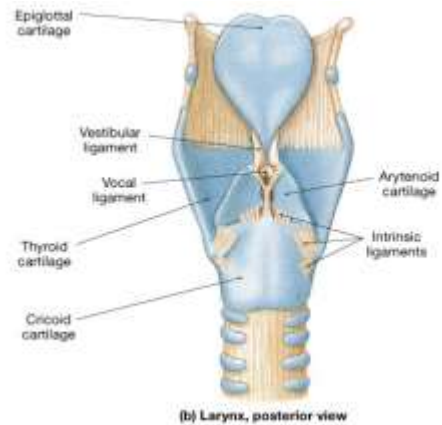

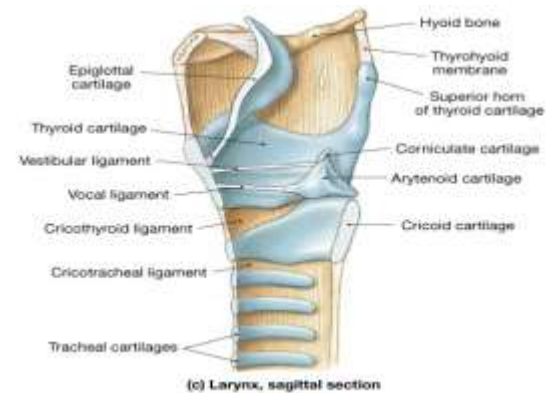

Airway/Anatomy/SN
SCAHS/Ms.Sineka M





THE LARYNX



- * It is an enlargement in the airway superior to the trachea and inferior to the pharynx.
- * It helps keep particles from entering the trachea and also houses the vocal cords.
- * It is composed of a framework of muscles and cartilage bound by elastic tissue



The Epiglottis

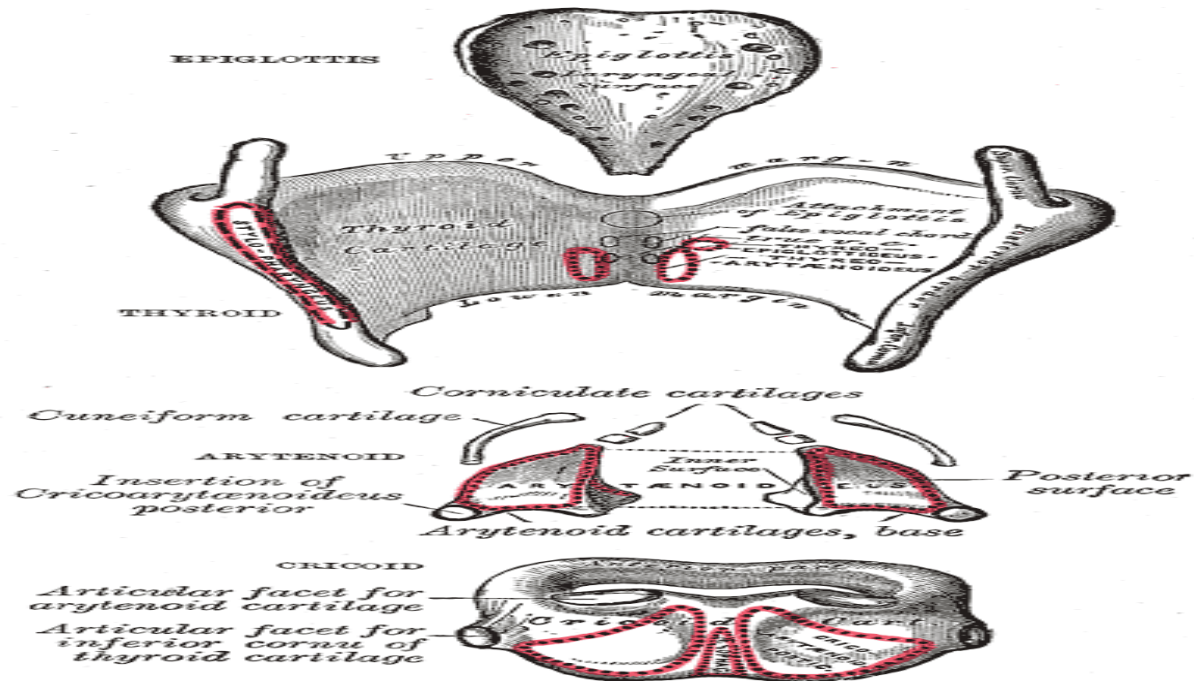



THE EPIGLOTTIS



- * It is a large leaf-shaped piece of cartilage.
- * A flap of cartilage that prevents food from entering the trachea (or windpipe).
- * During swallowing, there is elevation of the larynx







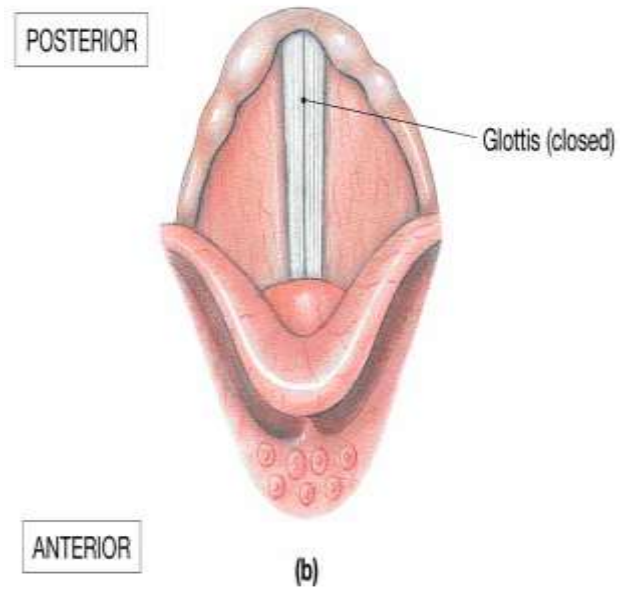



THE VOCAL CARDS



* Inside the larynx, 2 pairs of folds of muscle and connective tissues covered with mucous membrane make up the vocal cords.

a. The upper pair is the false vocal cords.

b. The lower pair is the true vocal cords.

c. Changing tension on the vocal cords controls pitch, while increasing the loudness depends upon increasing the force of air vibrating the vocal cords.





THE VOCAL CARDS



- * During normal breathing, the vocal cords are relaxed and the glottis is a triangular slit.
- * During swallowing, the false vocal cords and epiglottis close off the glottis.





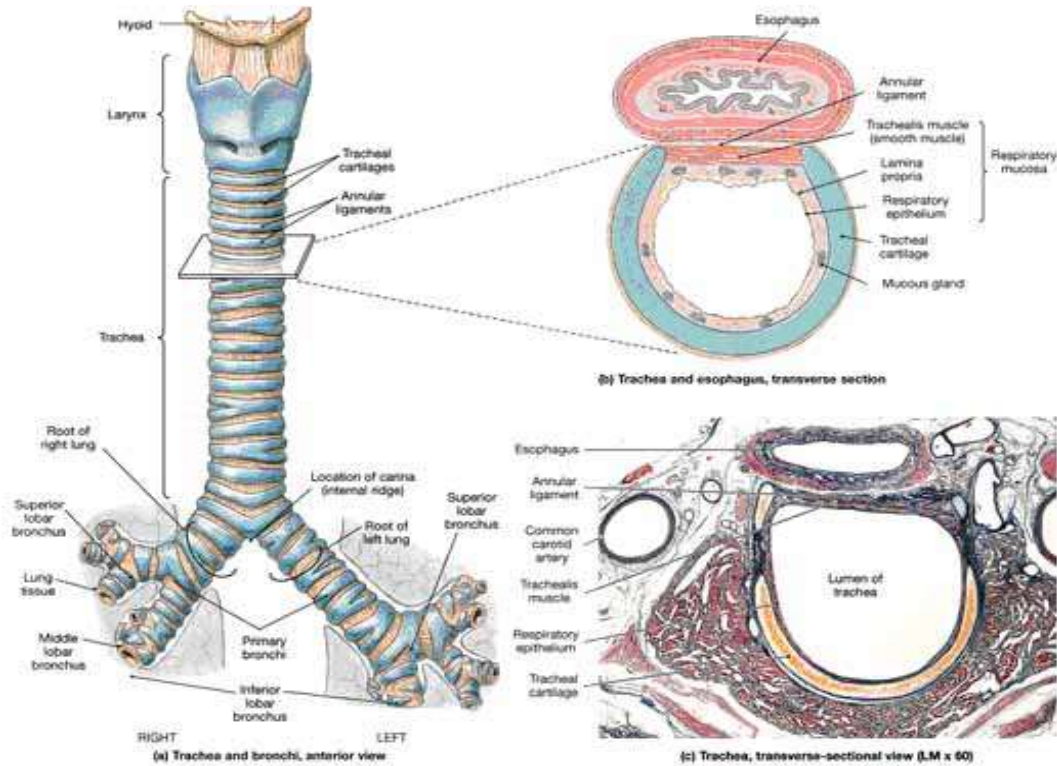



THE TRACHEA



- * It is a tubular passageway for air, located anterior to the esophagus
- * It extends from the larynx to the 5th thoracic vertebra where it divides into the right and left bronchi.





THE TRACHEA



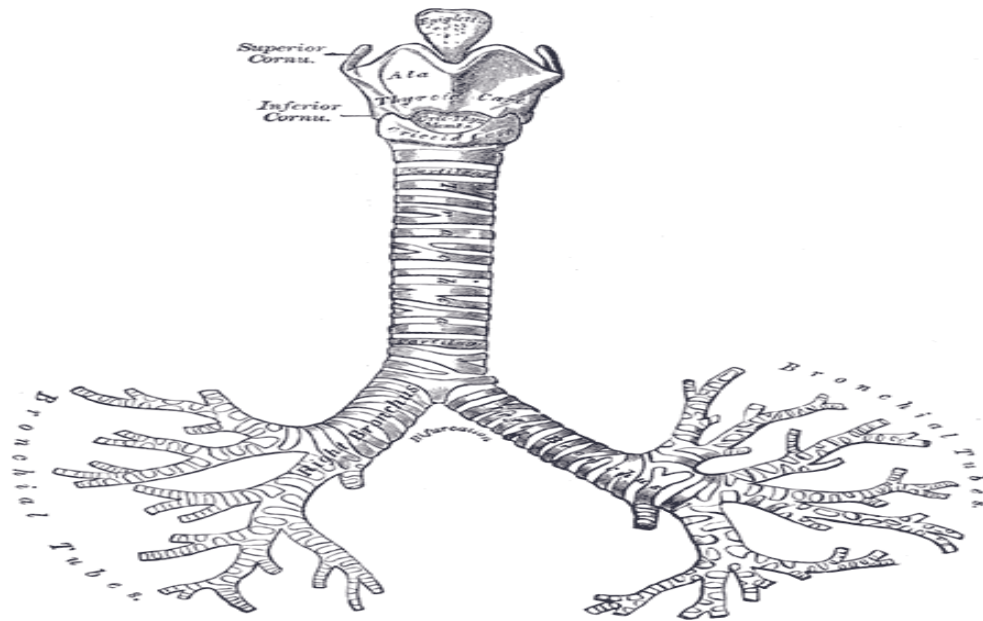

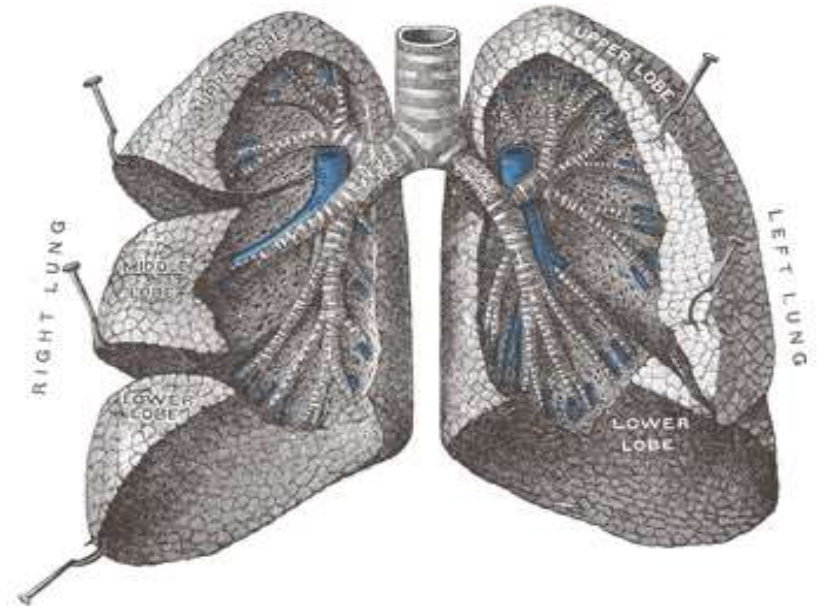

THE TRACHEA



- * The inner wall of the trachea is lined with ciliated mucous membrane with many goblet cells that serve to trap incoming particles.
- * The tracheal wall is supported by 20 incomplete cartilaginous rings.







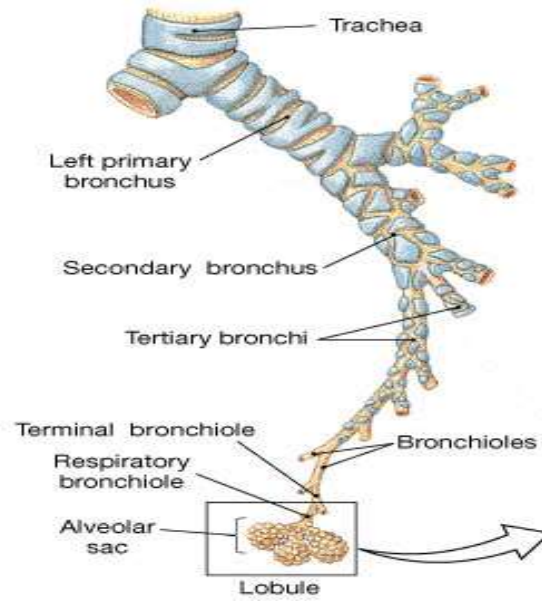



BRONCHI



- * The Bronchi are the two main air passages into the lungs.

- * They are composed of the:
 - ** “Right Primary Bronchus”
 - leading to the right lung.

 - ** “Left Primary Bronchus”
 - leading to the left lung.



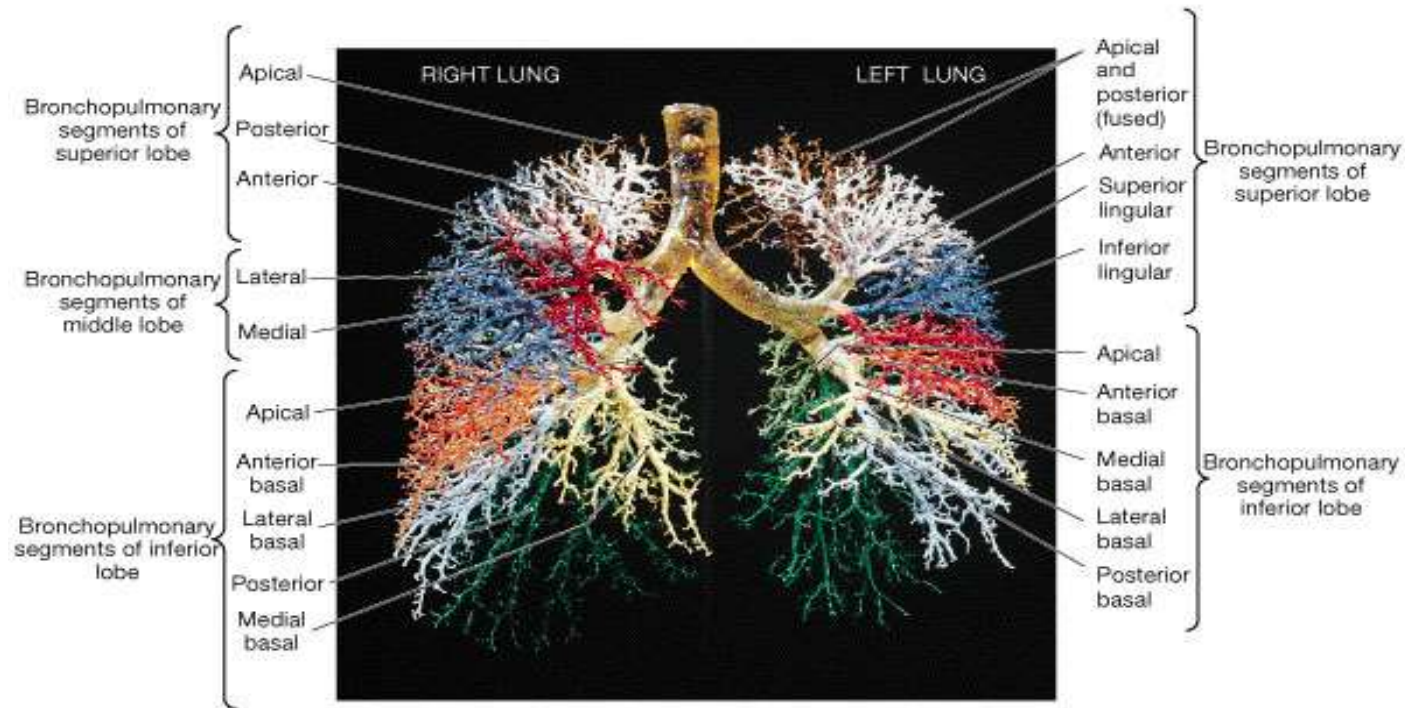

(d) The bronchial tree





The Bronchial Tree



- * The bronchial tree consists of branched tubes leading from the trachea to the alveoli.
- * The bronchial tree begins with the two primary bronchi, each leading to a lung.
- * The branches of the bronchial tree from the trachea are right and left primary bronchi; these further subdivide until bronchioles give rise to alveolar ducts which terminate in alveoli.
- * It is through the thin epithelial cells of the alveoli that gas exchange between the blood and air occurs.





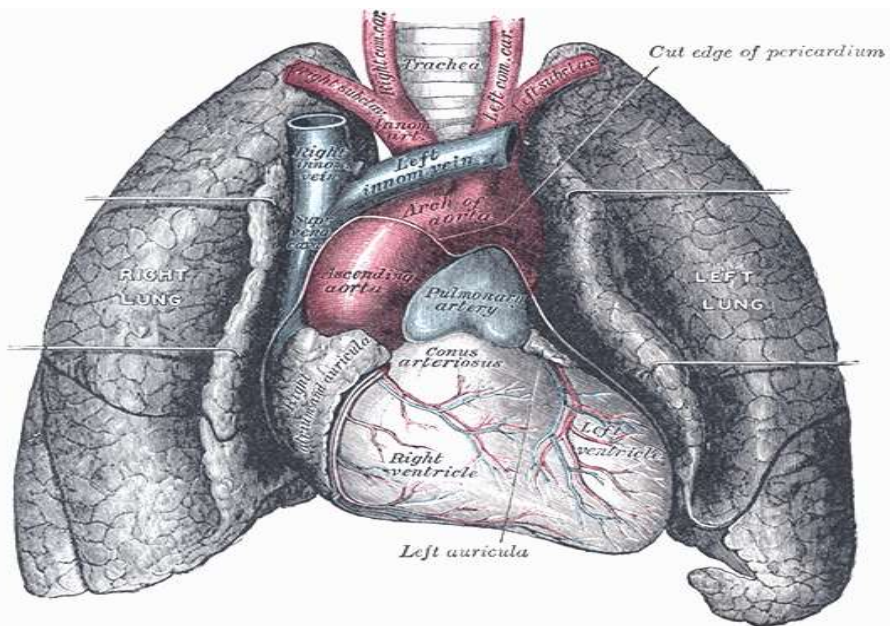

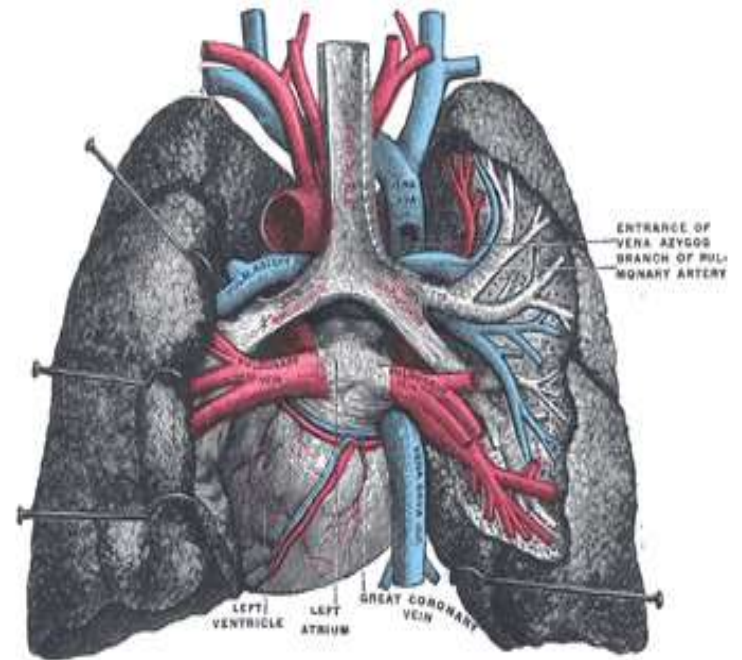



THE LUNGS

- The paired soft, spongy, cone-shaped lungs, separated medially by the mediastinum and are enclosed by the diaphragm and thoracic cage.
- 2 layers of serous membrane, collectively known as pleural membrane, enclose and protect each lung.
 - ** *Parietal Pleura*
 - outer layer attached to the thoracic cavity
 - ** *Visceral Pleura*
 - inner layer covering the lung itself





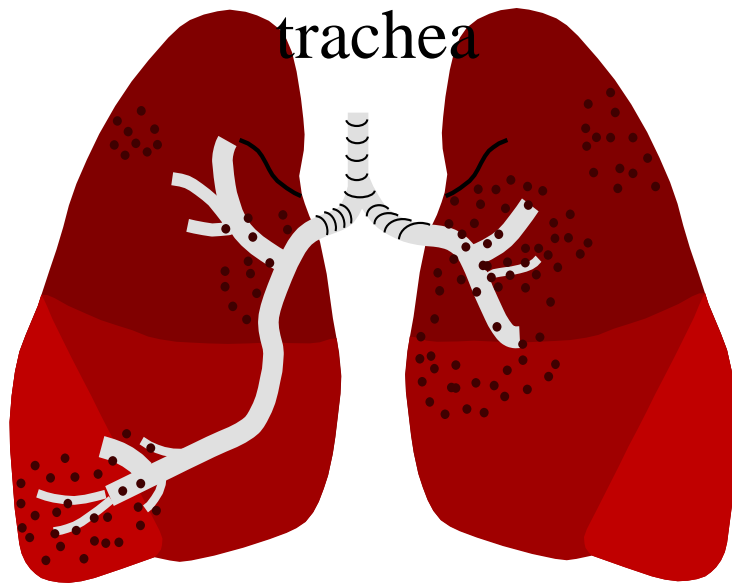

Right-3 lobes

Left-2 lobes

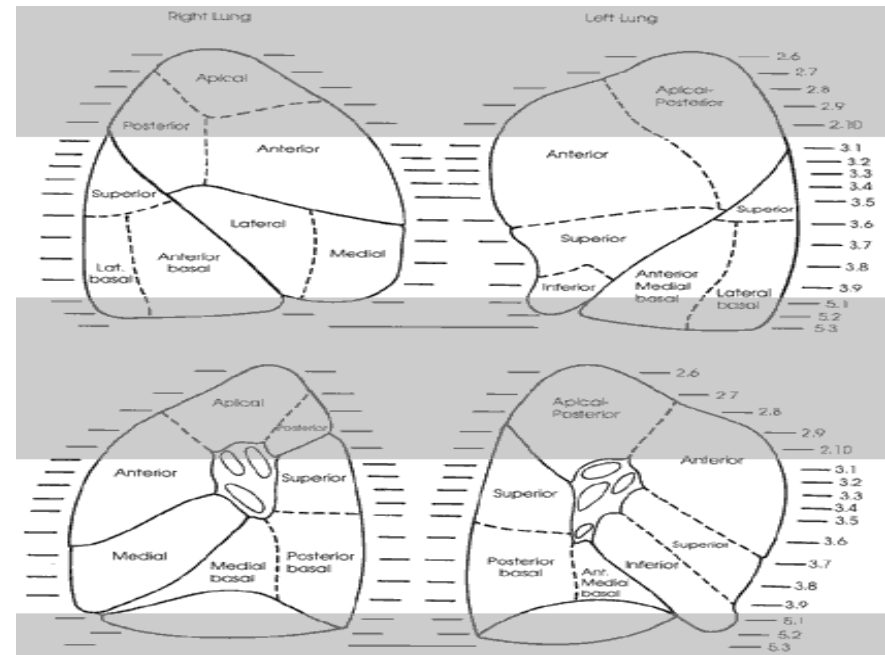



THE LUNGS





- * The two organs that extract oxygen from inhaled air and expel carbon dioxide in exhaled air.
- * This is the main and primary organ of the Respiratory System.
- * The bronchus and large blood vessels enter each lung.

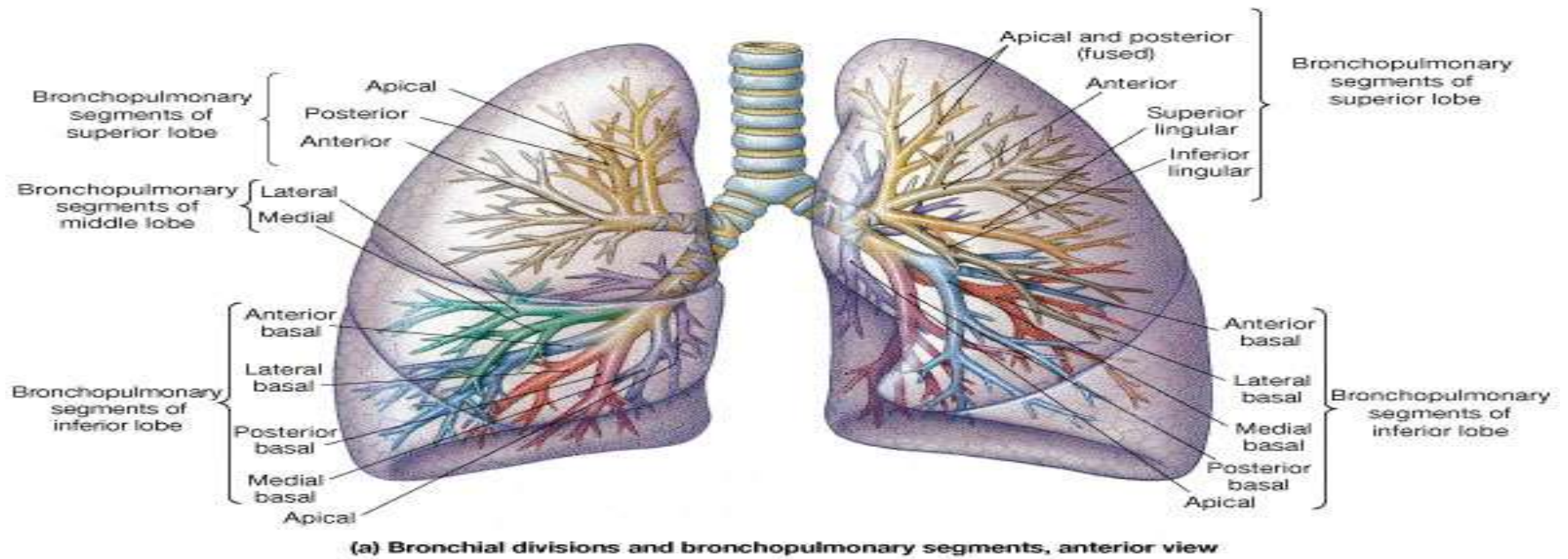



Lobes of the Lungs



- * The right lung has three lobes.
- * The left lung has two lobes.
- * Each lobe is composed of lobules that contain air passages, alveoli, nerves, blood vessels, lymphatic vessels, and connective tissues.



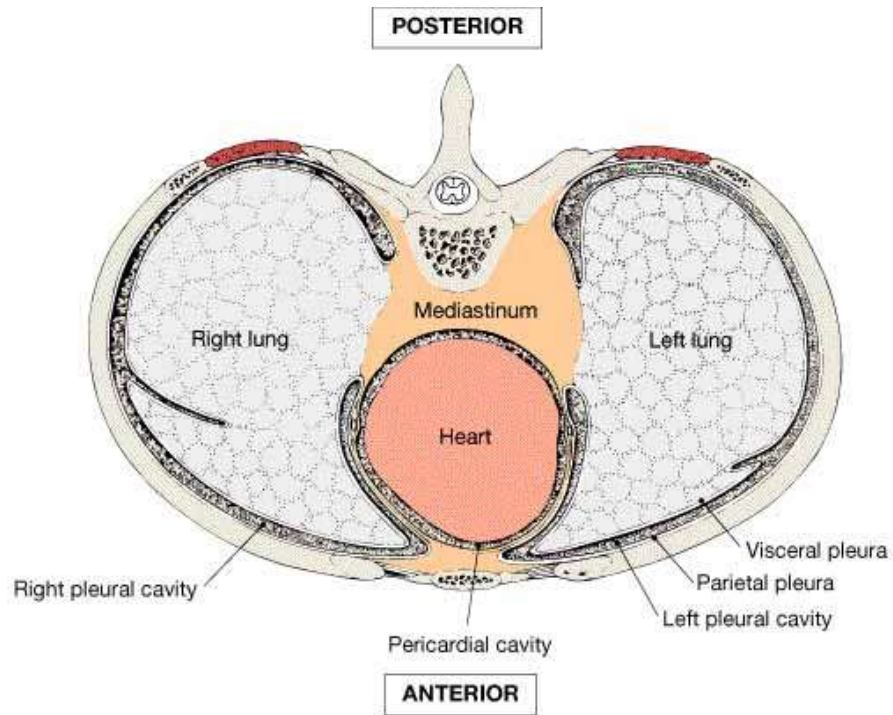

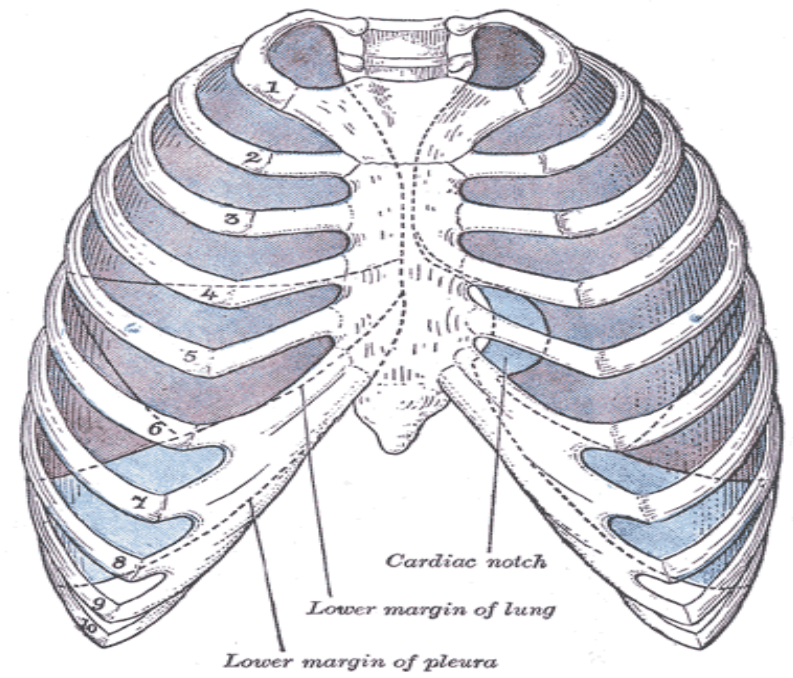



The Pleural Cavities





- * A layer of serous membrane, between the visceral pleura and the parietal pleura.
- * It contains a lubricating fluid secreted by the membranes that prevents friction between the membranes and allows their easy movement on one another during breathing.



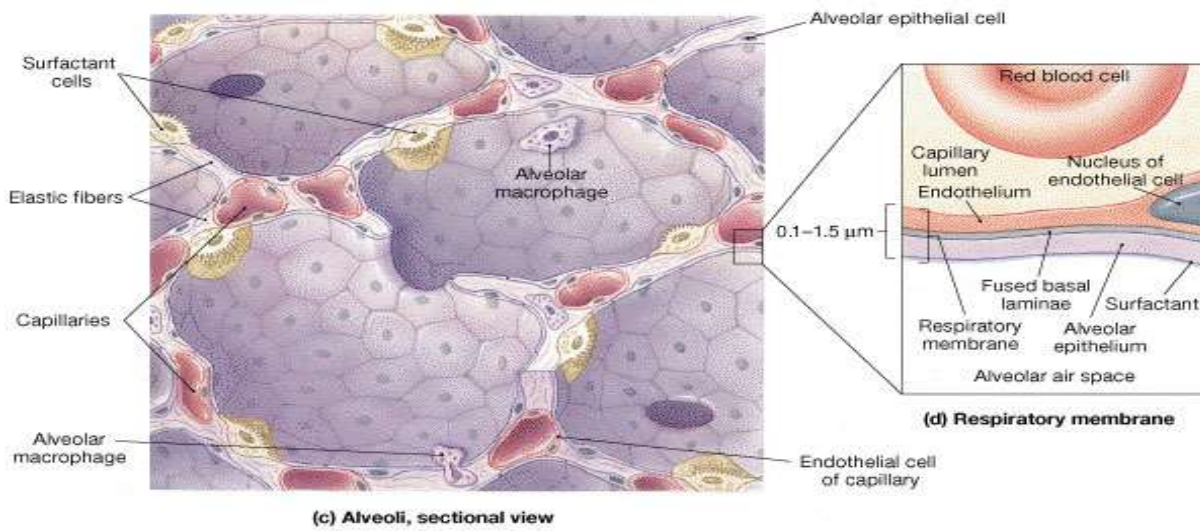

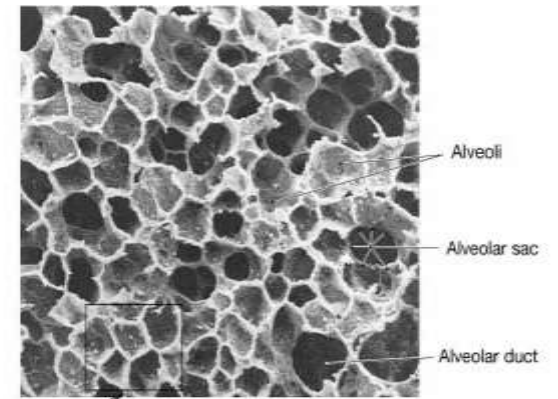

(b) SEM of lung alveoli



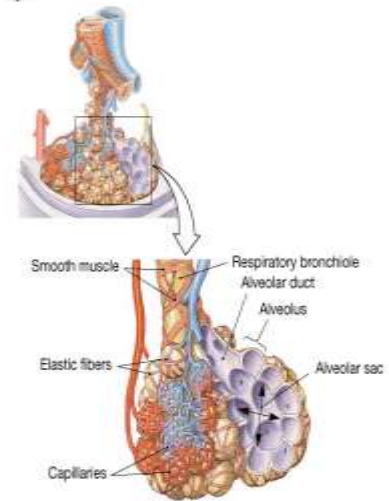

(a) Alveolar organization





The Alveoli



- * They are cup-shaped out pouching lined by epithelium and supported by a thin elastic basement membrane.
- With that you can imagine having bunch of grapes with each grape indicating and alveolus.
- * Alveolar sacs are 2 or more alveoli that share a common opening.
- * This is where the primary exchange of gases occur.







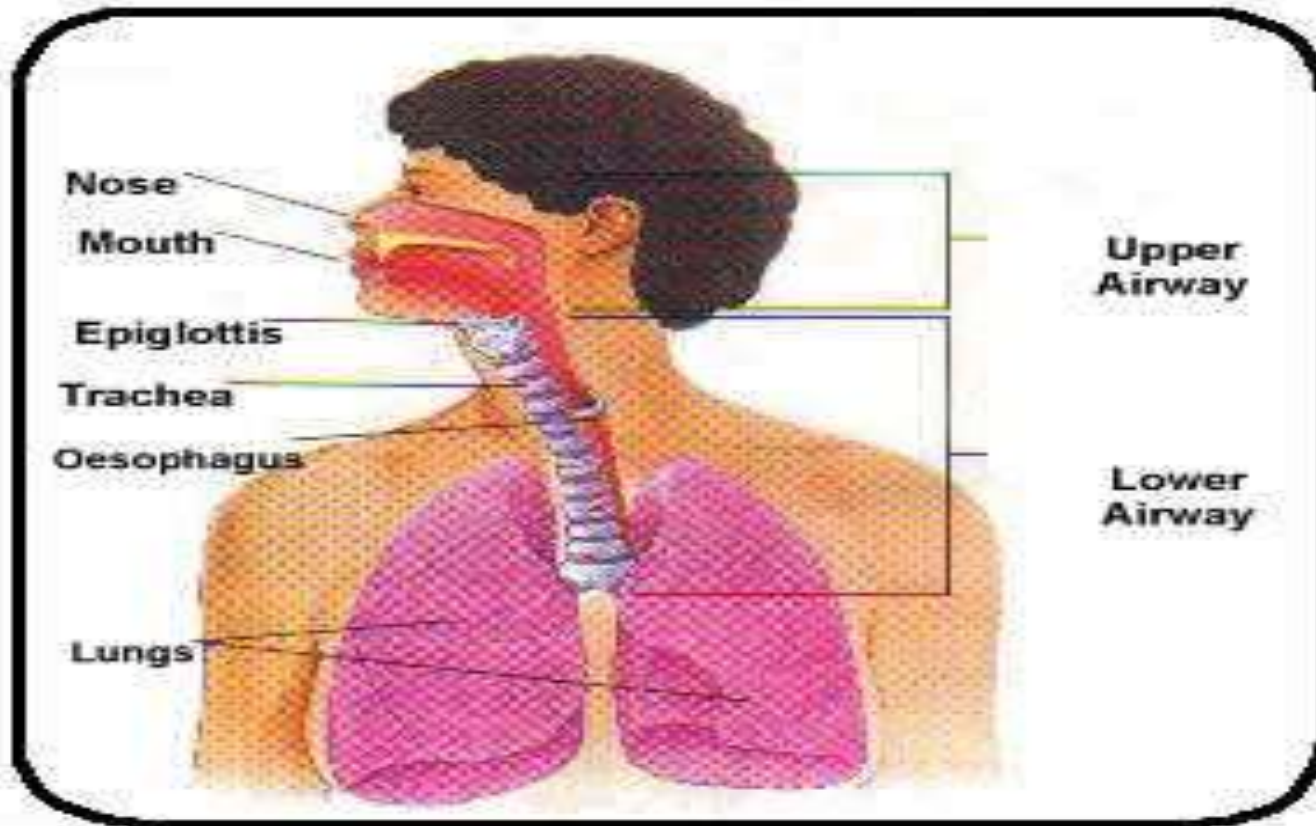

ASSESSMENT



- What is the Structure of Trachea ?
- What is Bronchial tree ?