



SNS COLLEGE OF ALLIED HEALTH SCIENCES
SNS Kalvi Nagar, Coimbatore - 35
Affiliated to Dr MGR Medical University, Chennai



DEPARTMENT OF CARDIOPULMONARY PERFUSION CARE
TECHNOLOGY

COURSE NAME: PATHOLOGY II

II YEAR

UNIT II : PATHOLOGY OF LUNG

TOPIC : ARDS



Introduction



- During life, the right and left lungs are soft and spongy and very elastic.
- In the child, they are pink, but with age, they become dark and mottled because of the inhalation of dust particles.



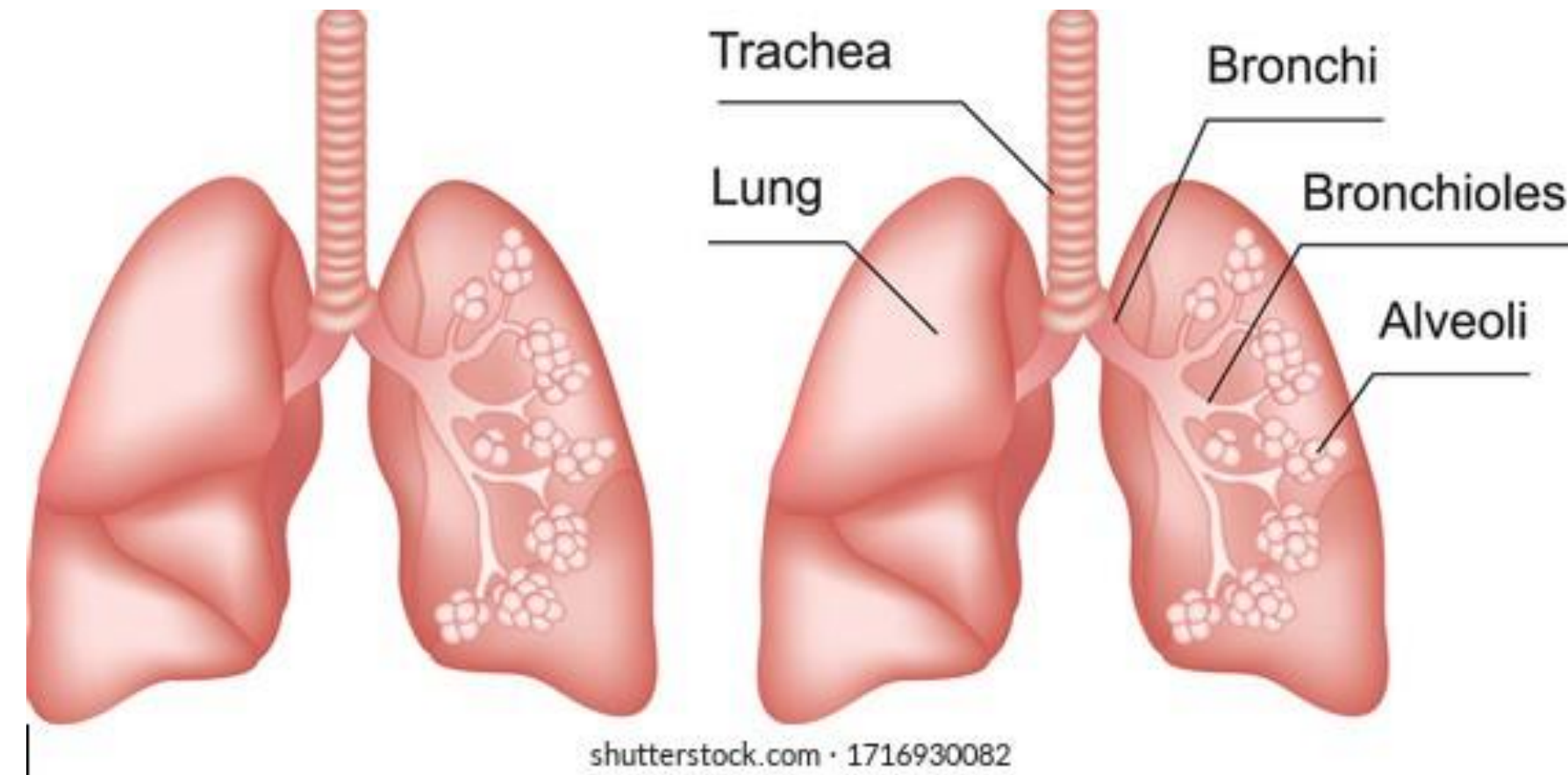

Anatomy of Lung



RIGHT LUNG:

- The normal *adult right lung* weighs 375 to 550 gm (average 450 gm)
- It divided by two fissures (oblique and horizontal) into three lobes—the upper, middle and lower lobes.



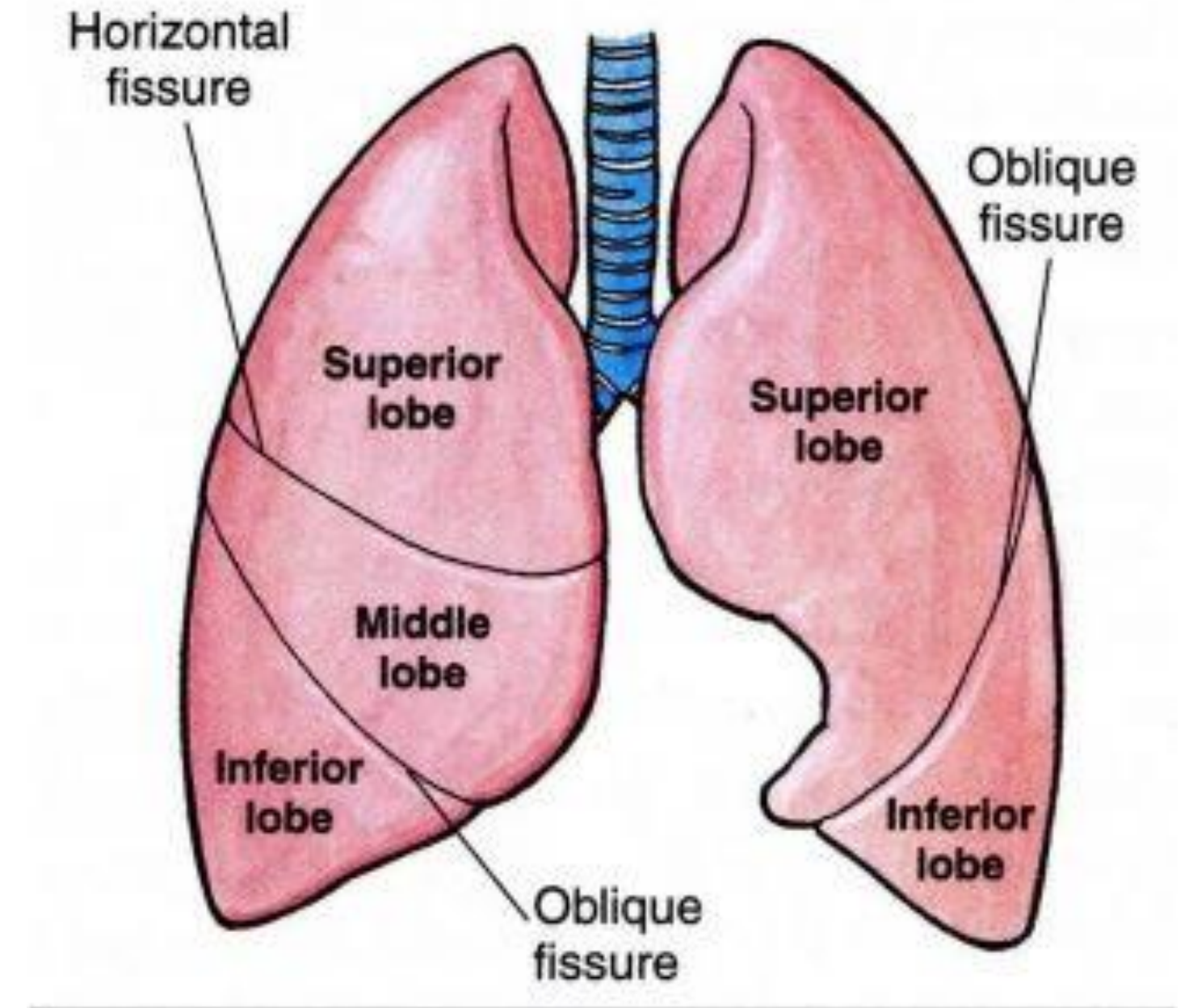

Anatomy of Lung

LEFT LUNG:

- The weight of the normal *adult left lung* is 325 to 450 gm (average 400 gm)
- It has one fissure (oblique) dividing it into two lobes—the upper and lower lobes
- The middle lobe is represented by the lingula



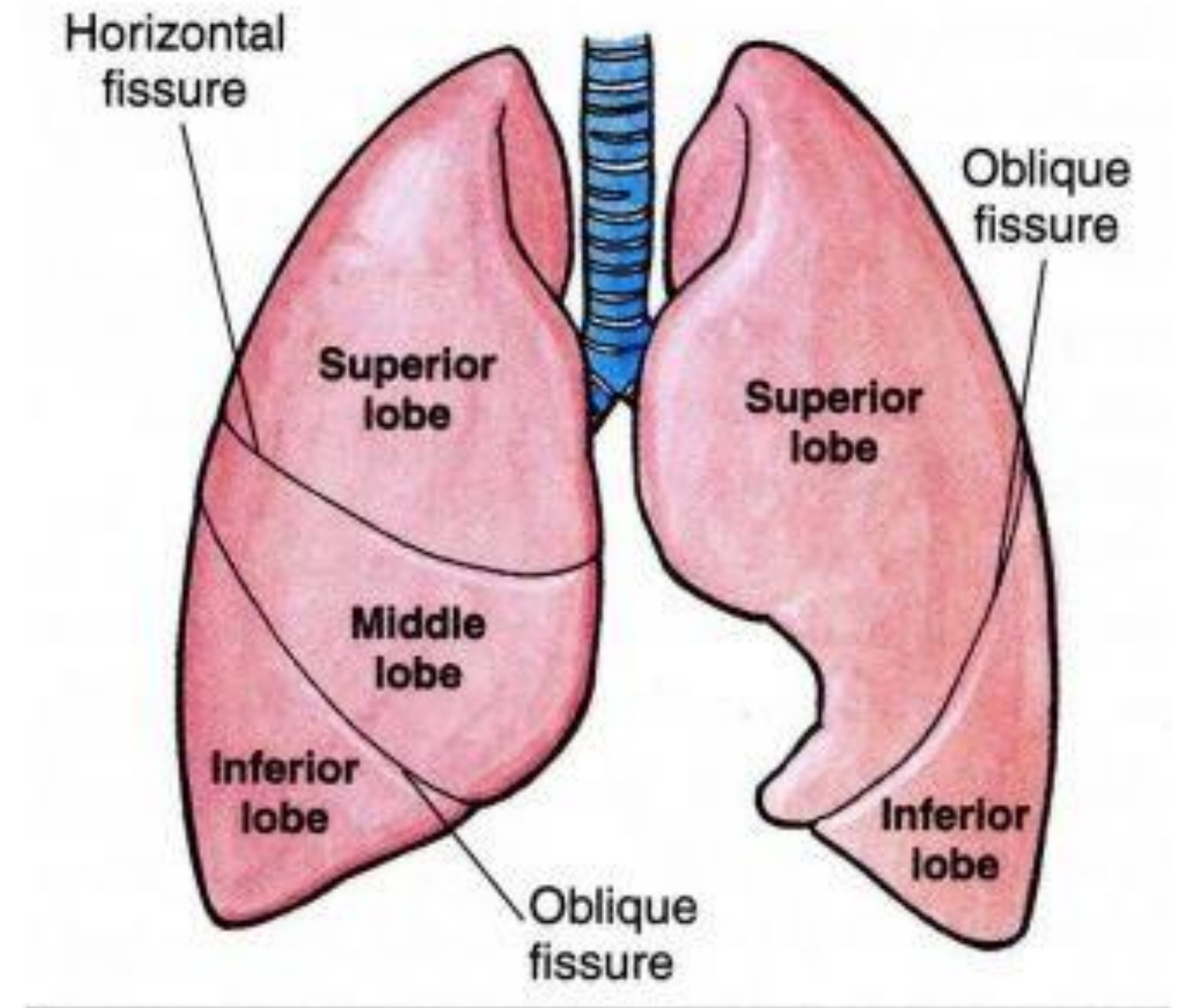

Airway of Lung

- The airways of the lungs arise from the trachea
- It divided into right and left main bronchi
- It divide and subdivide further, eventually terminating into the alveolar sacs

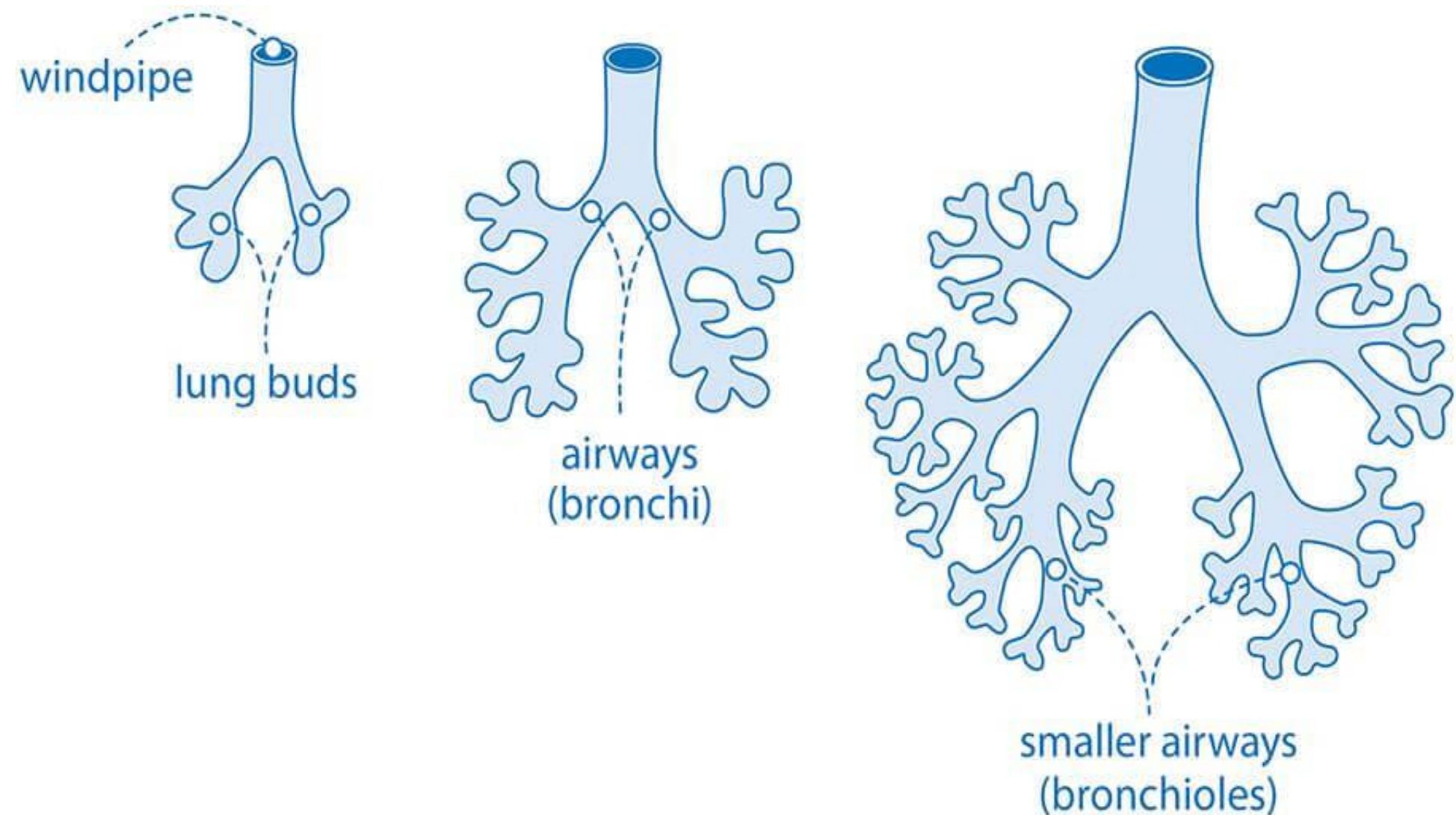

Airway of Lung

The part of the lung tissue distal to a terminal bronchiole is called an ***acinus***.

An acinus consists of 3 parts:

1. **respiratory bronchioles**
2. **Several alveolar ducts.**
3. **Alveolar sacs**

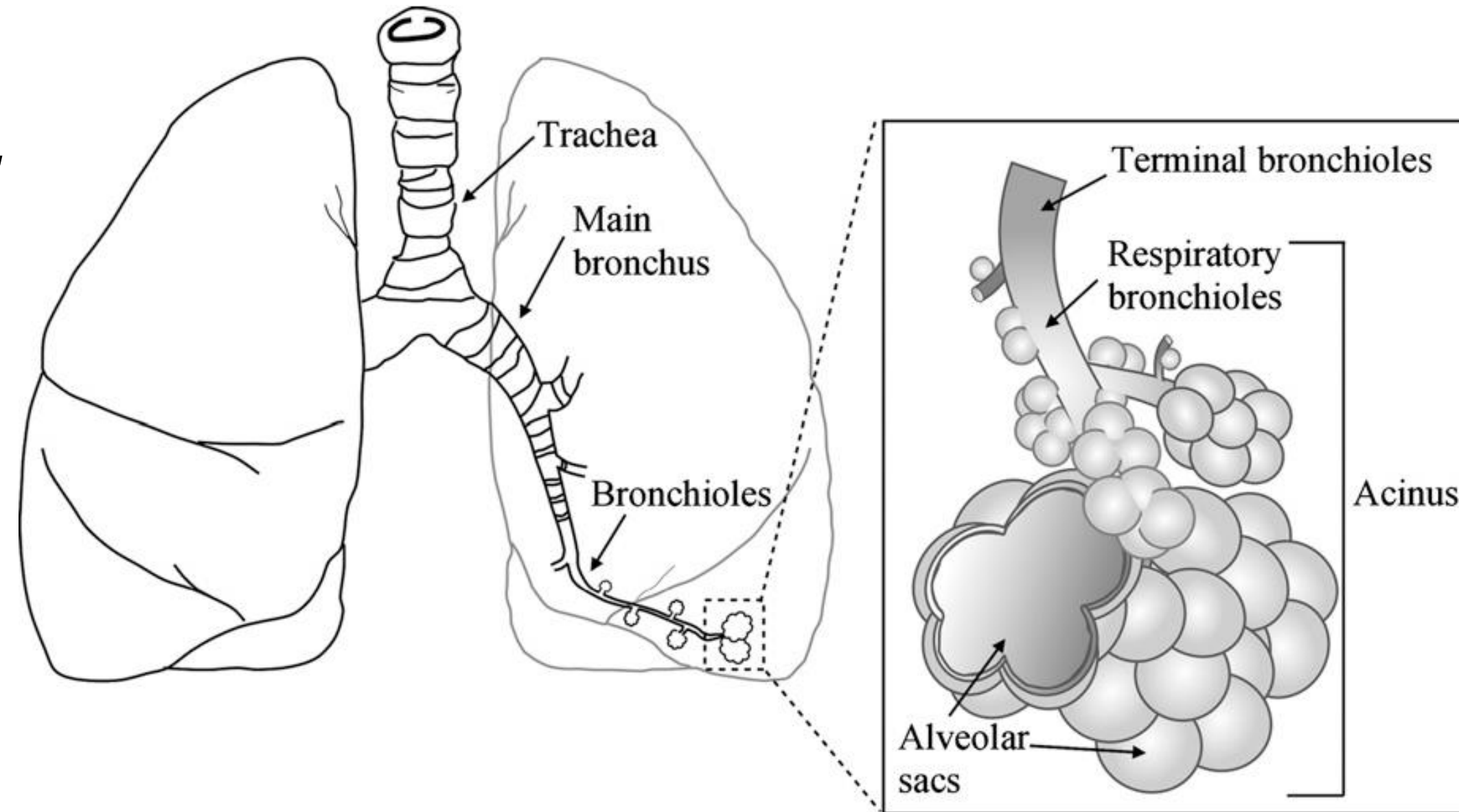

Pathology of Lung



- Paediatric lung disease (congenital and acquired)
- Pulmonary vascular disease (PVD)
- Pulmonary infections
- Chronic obstructive pulmonary disease (COPD)
- Chronic restrictive pulmonary disease
- Tumours of lungs





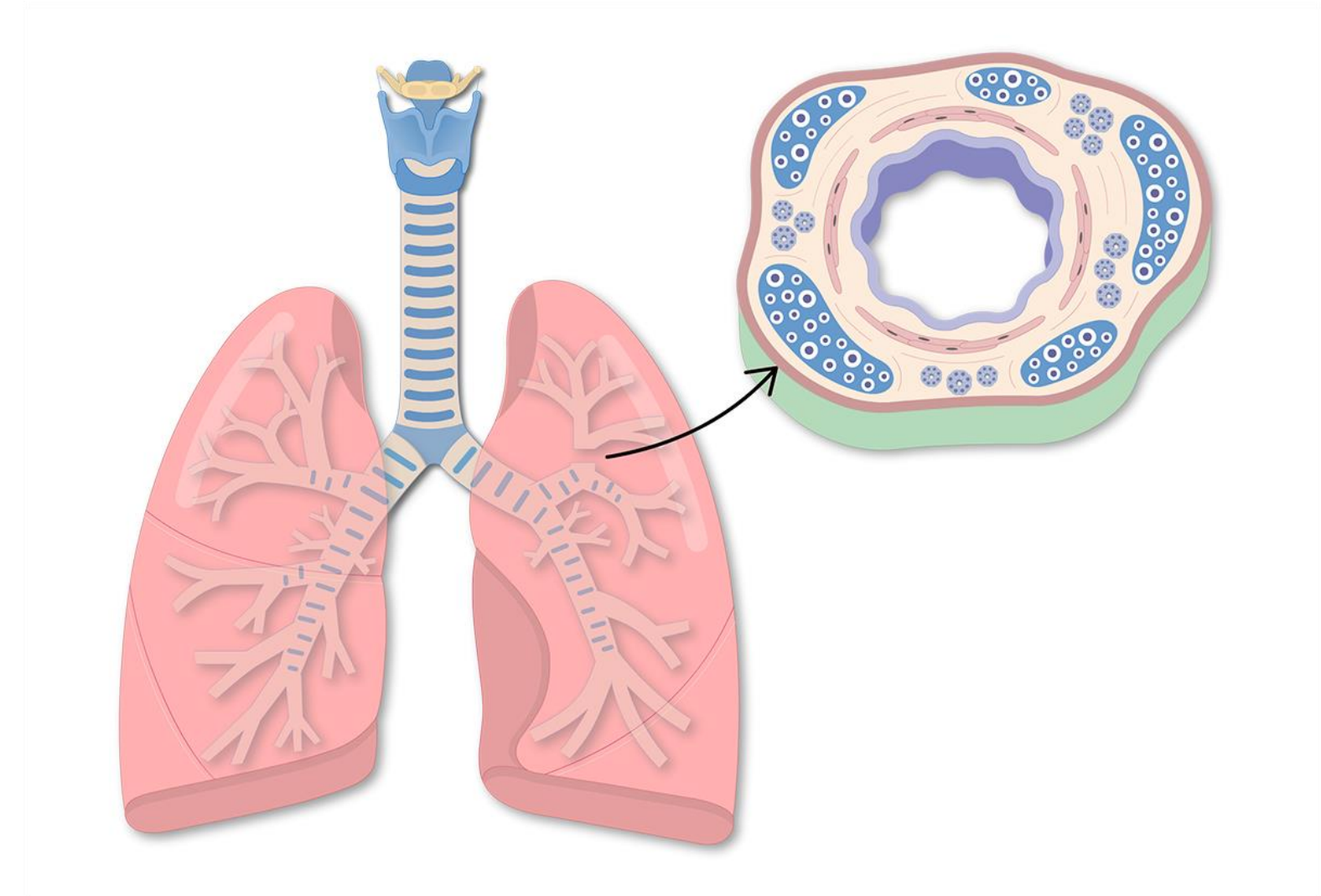

Paediatric lung disease

There are more number of congenital abnormalities of lungs. Some of them are,

- **Congenital cysts**
- **Broncho-pulmonary Sequestration**
- **Acute Respiratory Distress Syndrome (Hyaline membrane disease)**
- **Bronchopulmonary Dysplasia**
- **Atelectasis and Collapse**
- **Sudden Infant Death Syndrome**

Congenital Cysts

- Developmental defects involving deficiency of bronchial or bronchiolar cartilage, elastic tissue and muscle result in **congenital cystic disease of lungs**.
- These cysts may contain air or may get infected and become abscesses.
- Cysts may rupture into bronchi producing haemoptysis, or into the pleural cavity producing pneumothorax.

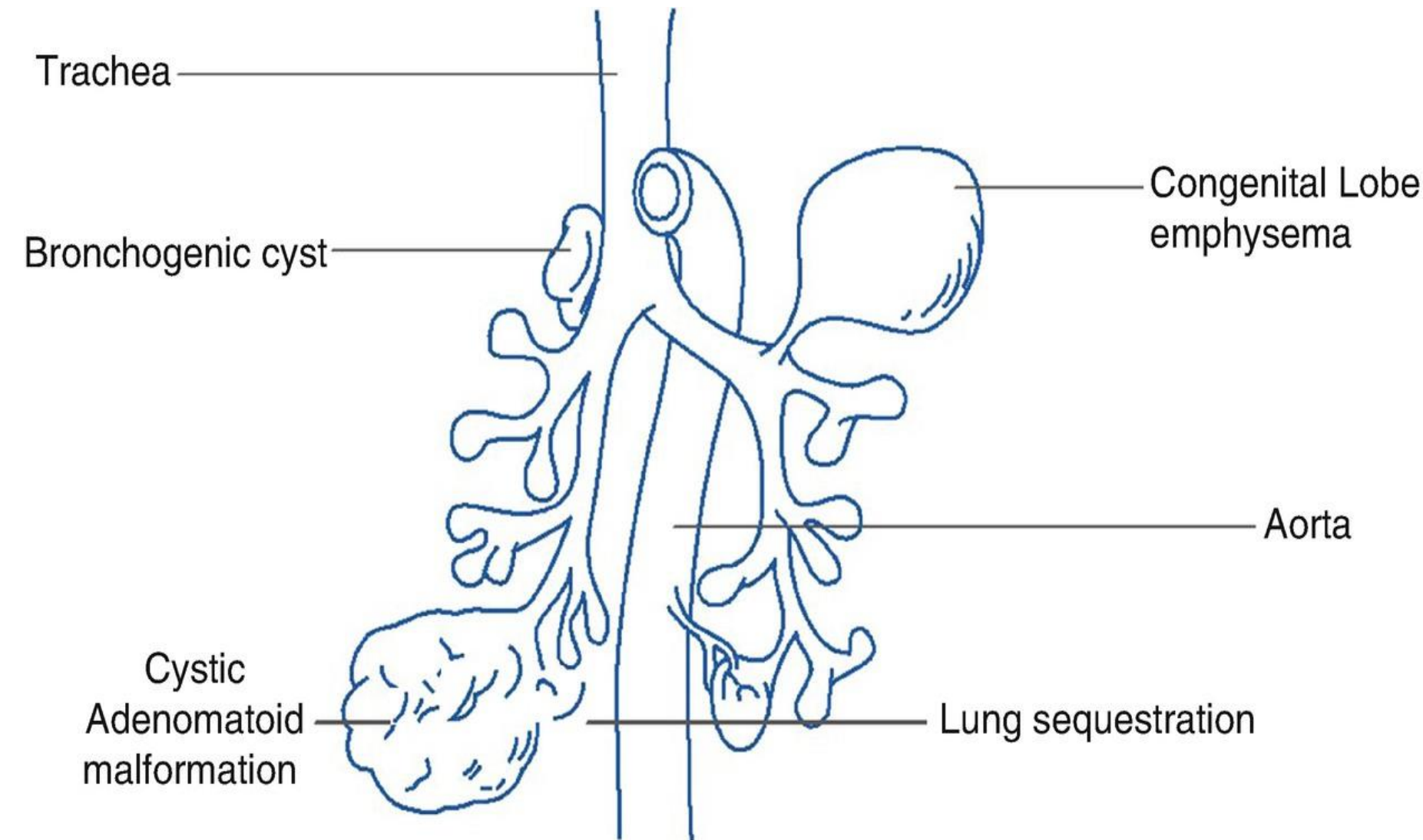



Bronchopulmonary Sequestration





- Sequestration is the presence of lobes or segments of lung tissue which are not connected to the airway system.
- Sequestration may be Intralobar or Extralobar.





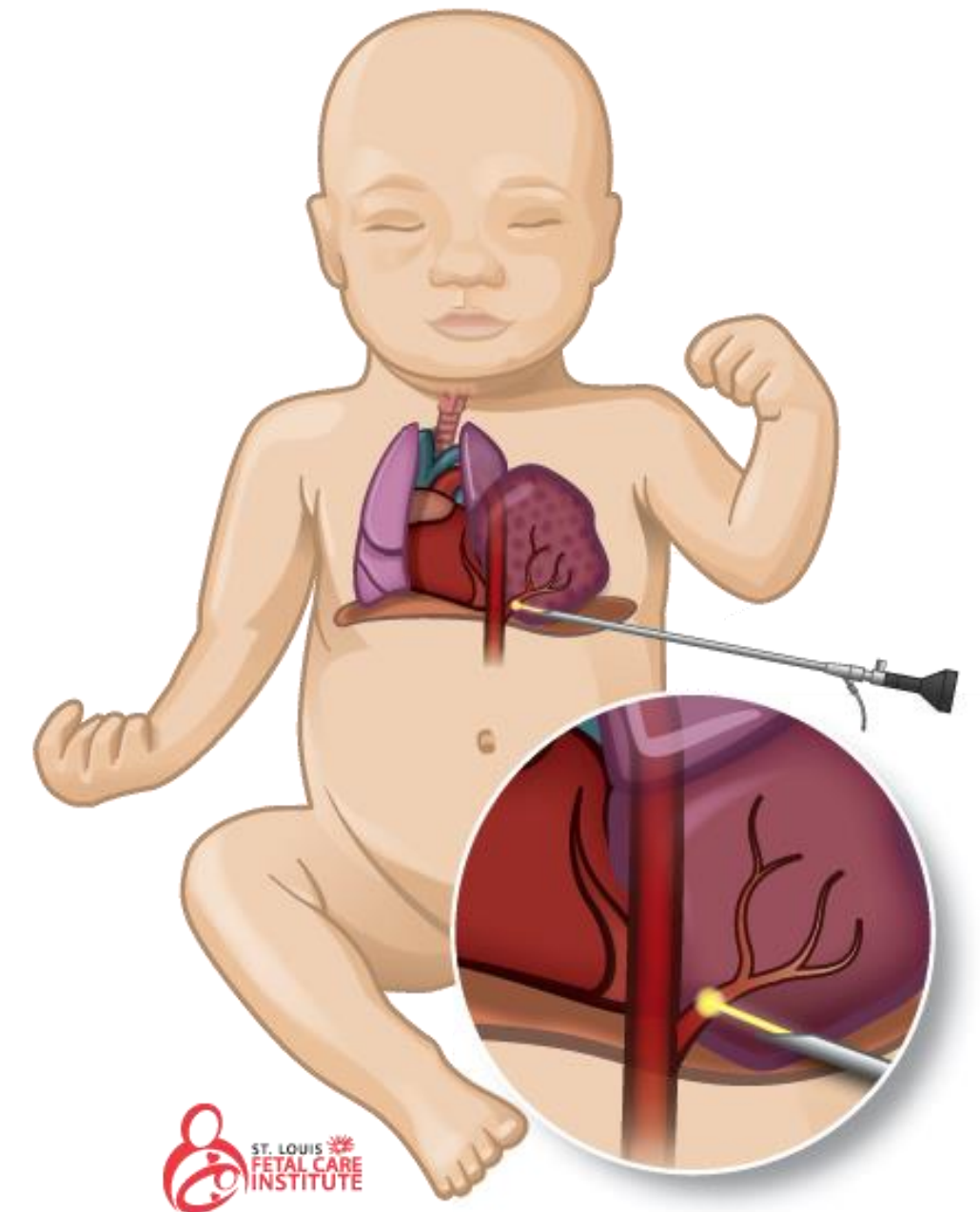

ARDS (Acute Respiratory Distress Syndrome)



ARDS



- Acute Respiratory Distress Syndrome (ARDS) is a life threatening lung condition that prevents enough oxygen from getting into blood
- Other names of ARDS
 1. Adult hyaline-membrane disease
 2. Adult respiratory insufficiency syndrome
 3. High output respiratory failure
 4. Congestive atelectasis
 5. Haemorrhagic lung syndrome
 6. Stiff-lung syndrome
 7. Shock lung
 8. White lung

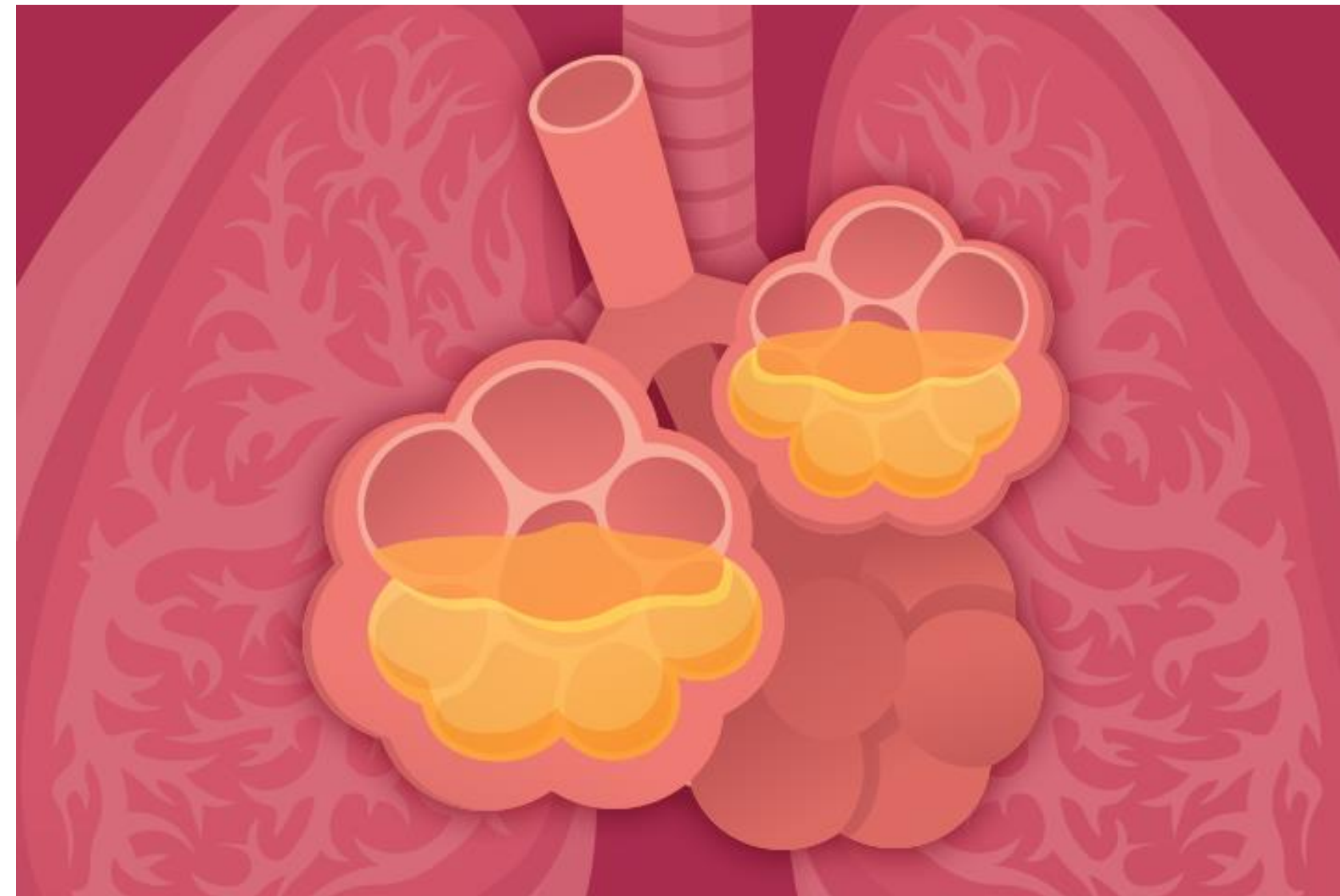

Definition



Acute respiratory distress syndrome (ARDS) is a sudden and progressive form of acute respiratory failure in which the ***alveolar capillary membrane becomes damaged and more permeable*** to intravascular fluid resulting in severe dyspnoea, hypoxemia and diffuse pulmonary infiltrates.





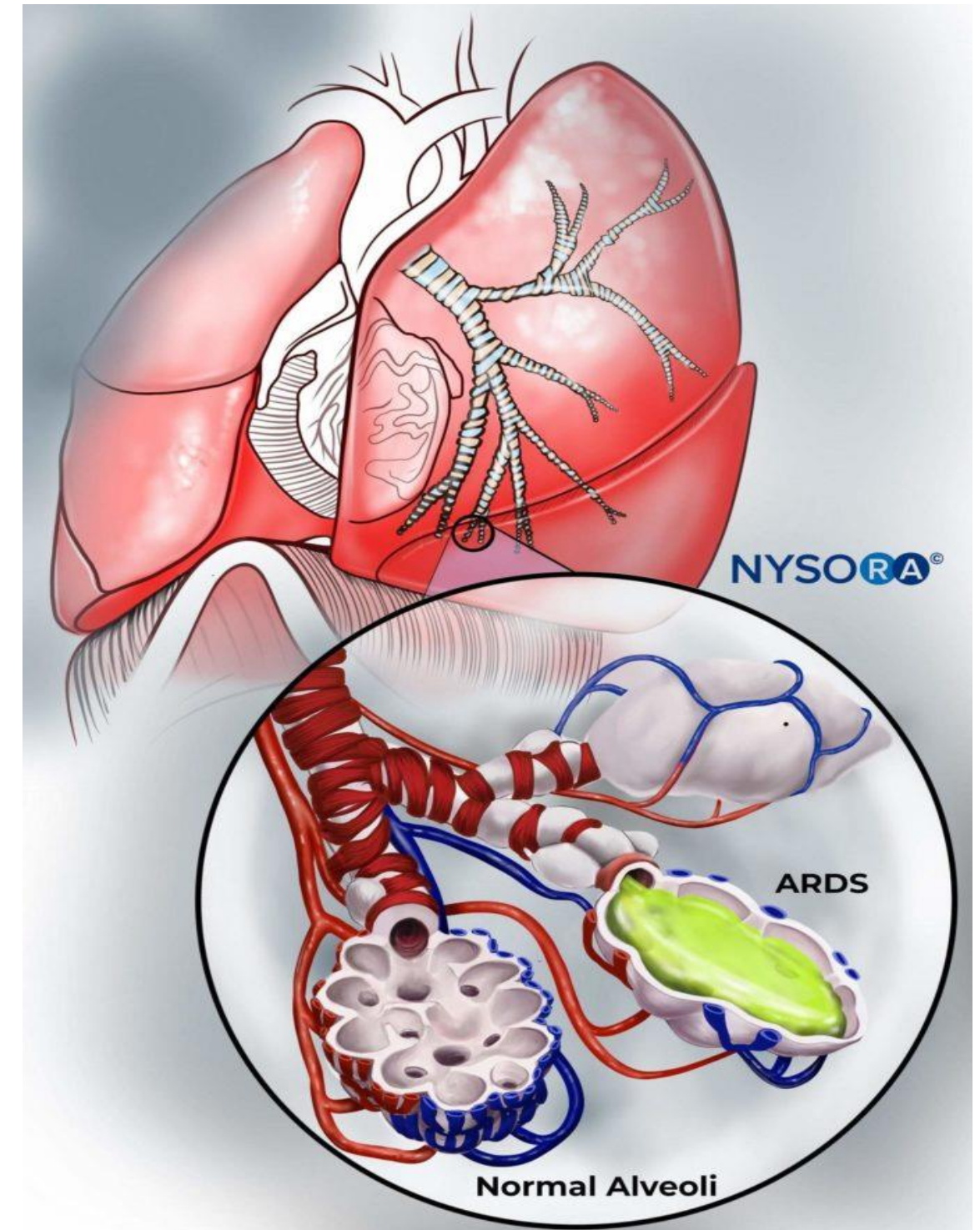

Clinical Features



- **Neonatal ARDS** occurring in new born infants begins with dyspnoea within a few hours after birth.
- Tachypnoea
- Hypoxia and
- Cyanosis in severe cases death may occur within a few hours.





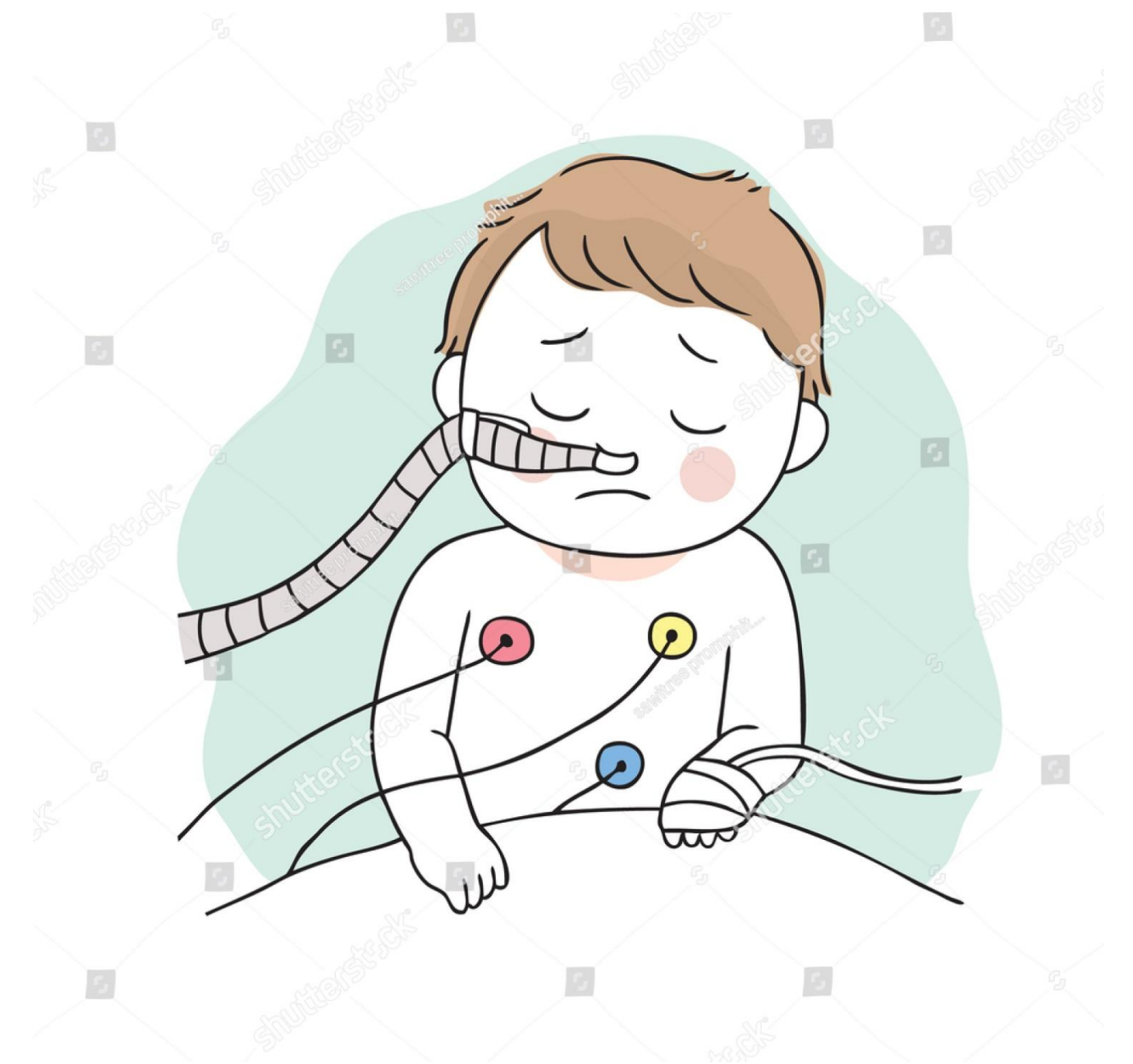



Clinical Features





Adult ARDS is known by other ways like,

- Shock-lung syndrome
- Diffuse alveolar damage (DAD)
- Acute alveolar injury
- Traumatic wet lungs
- Post-traumatic respiratory insufficiency





Neonatal Etiology





- Preterm infants
- Infants born to diabetic mothers
- Delivery by caesarean section
- Infants born to mothers with previous premature infants
- Excessive sedation of the mother causing depression in respiration of the infant
- Birth asphyxia from various causes such as coils of umbilical cord around the neck





Adult Etiology



- Shock due to sepsis, trauma, burns
- Diffuse pulmonary infections, chiefly viral pneumonia
- Pancreatitis
- Oxygen toxicity
- Inhalation of toxins and irritants e.g. smoke, war gases, nitrogen dioxide, metal fumes etc.
- Narcotic overdose
- Drugs e.g. salicylates, colchicine
- Aspiration pneumonitis
- Fat embolism
- Radiation.





Pathophysiology

3 phases

- 1) **Exudative phase** - **Hyaline Membrane** - 0 to 7 day
- 2) **Proliferative phase** - **Interstitial Inflammation** - 7 to 21 day
- 3) **Fibrotic phase** - **Fibrosis** - after 21 days



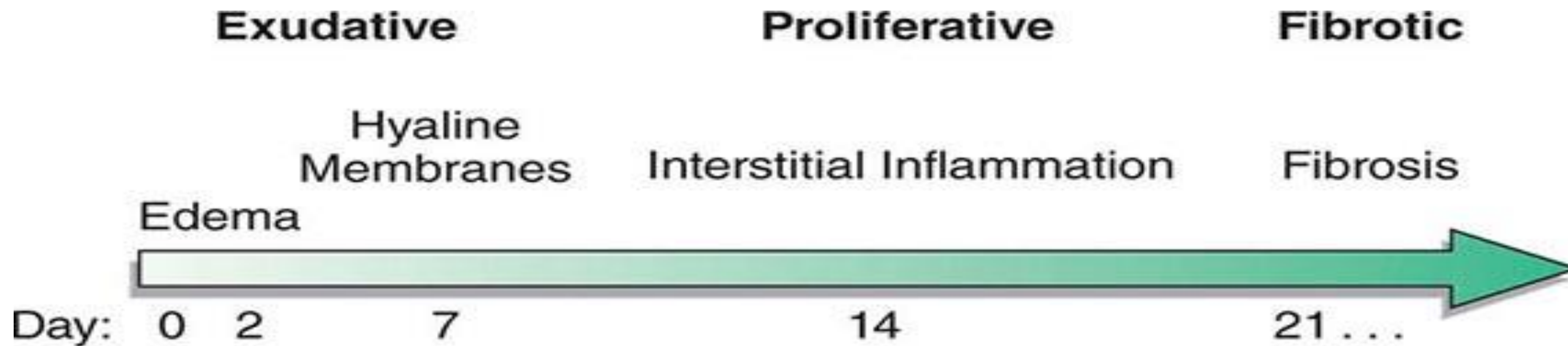

Exudate Phase

- Direct or indirect injury to the alveolus causes **alveolar macrophages** to release **pro-inflammatory cytokines**
- Cytokines attract neutrophils into the alveolus and interstitium, where they damage the **alveolar-capillary membrane (ACM)**.
- ACM integrity is lost, interstitial and alveolus fills with **proteinaceous fluid**, surfactant can no longer support alveolus (**loss of surfactant**)



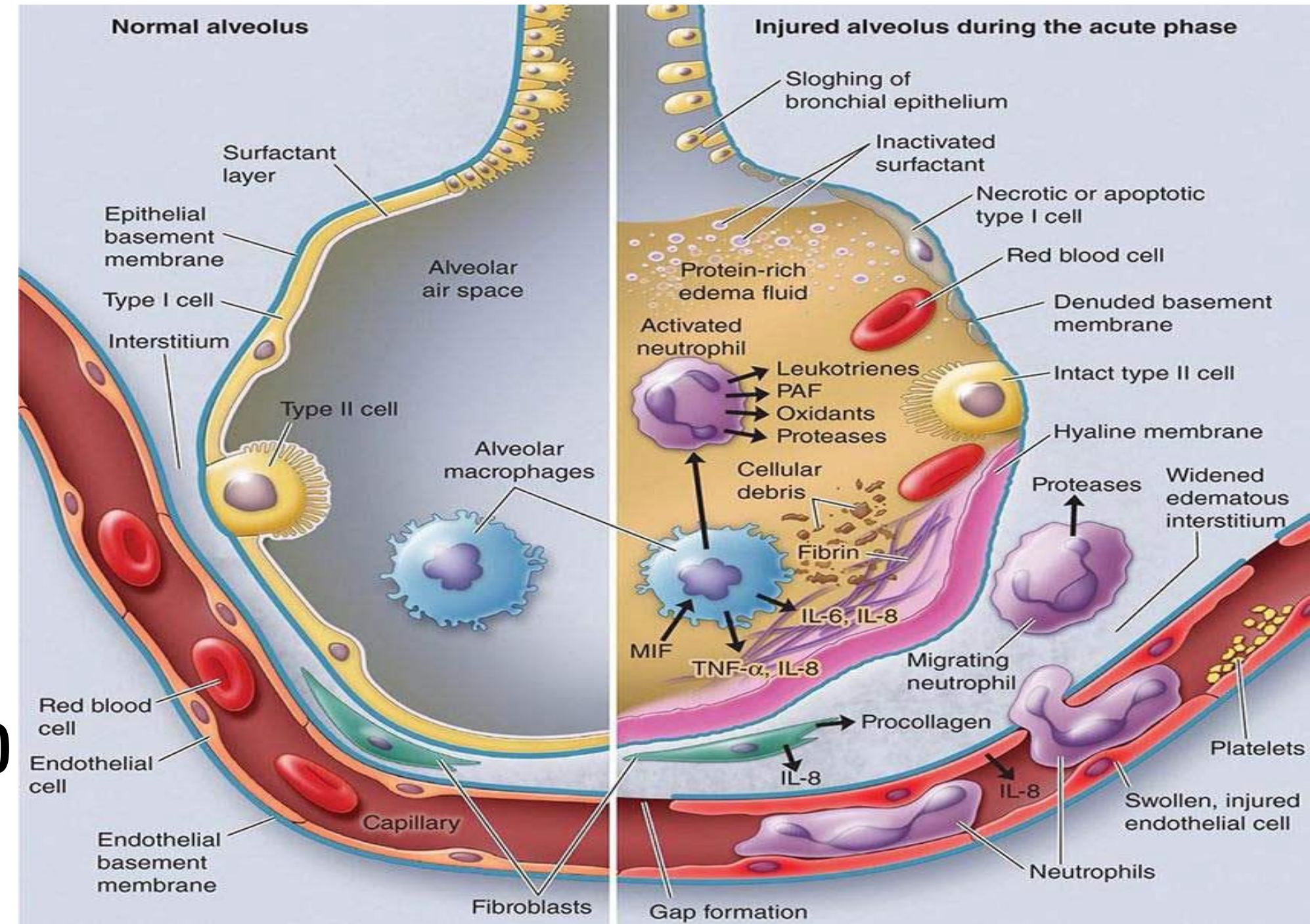

Exudate Phase

- Neutrophilic Infiltrate
- Alveolar Haemorrhage
- Proteinaceous Pulmonary Oedema
- Cytokines (TNF, IL1,8)
 - » ↑ Inflammation
 - » ↑ Oxidative Stress and Protease Activity
 - » ↓ Surfactant Activity
- Elastase - induced capillary and alveolar damage
 - » ↑ Alveolar flooding
 - » ↓ Fluid clearance



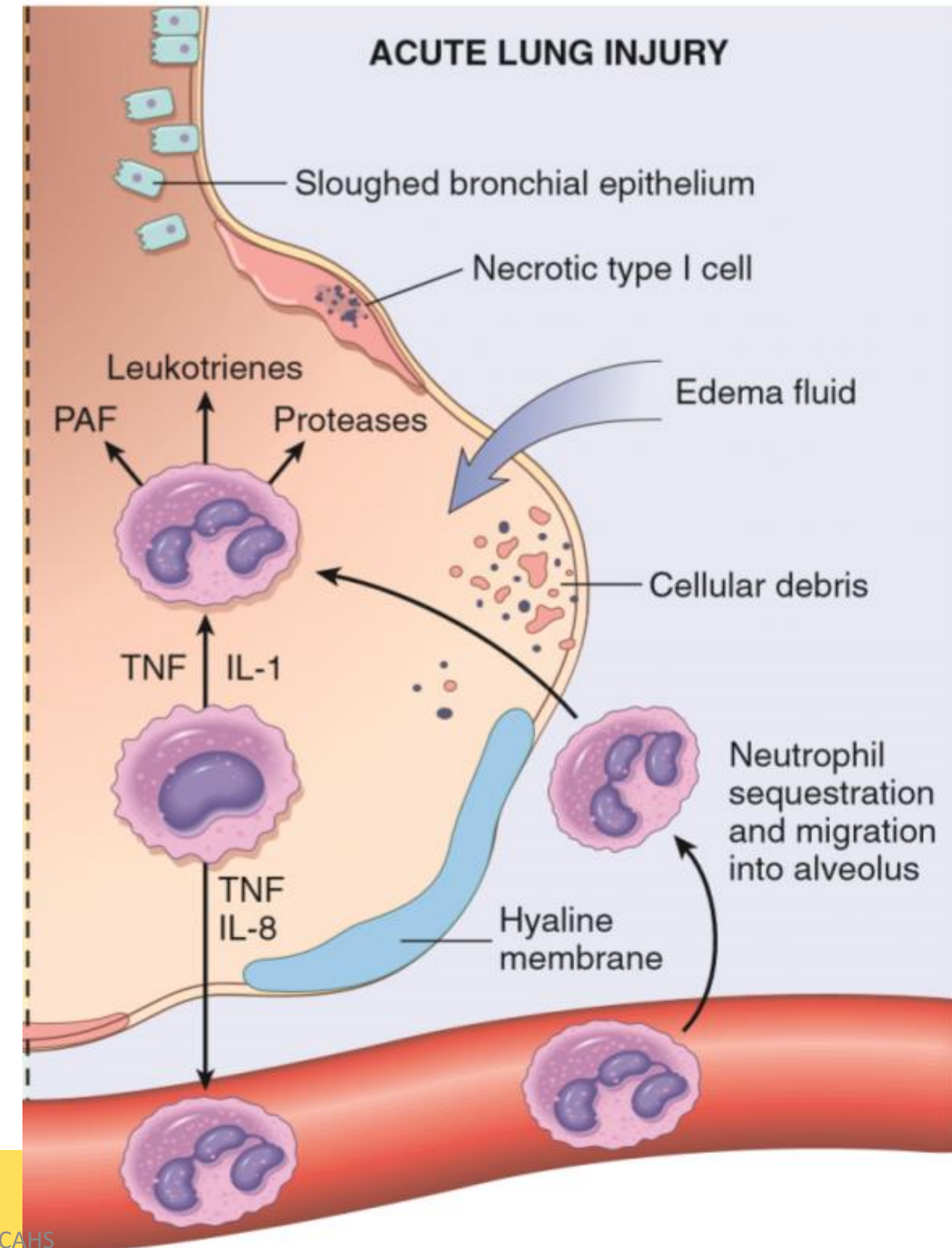

Exudate Phase

Increased vascular permeability



Type 1 – pneumocytes necrosis



Intra-alveolar oedema



Fibrin deposition



Formation of hyaline membranes



Loss of surfactant



Collapse

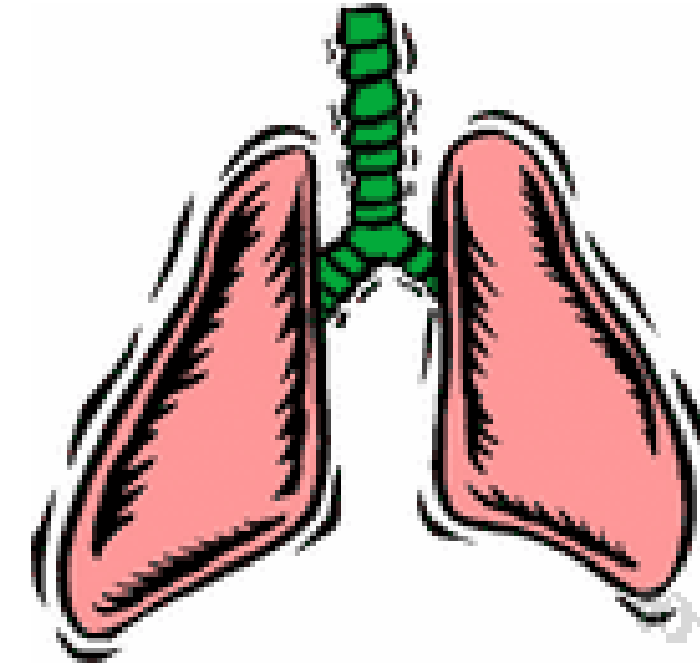

'Stiff lung'



Proliferative Phase

- Lasts around 7-21 days
- **Initiation of lung repair occurs**
- Organisation of alveolar exudates shift from PMN to lymphocyte rich infiltrate
- Type II Pneumocyte synthesize surfactant
- Proliferate differentiate into Type I cells
- Re-line alveolar walls

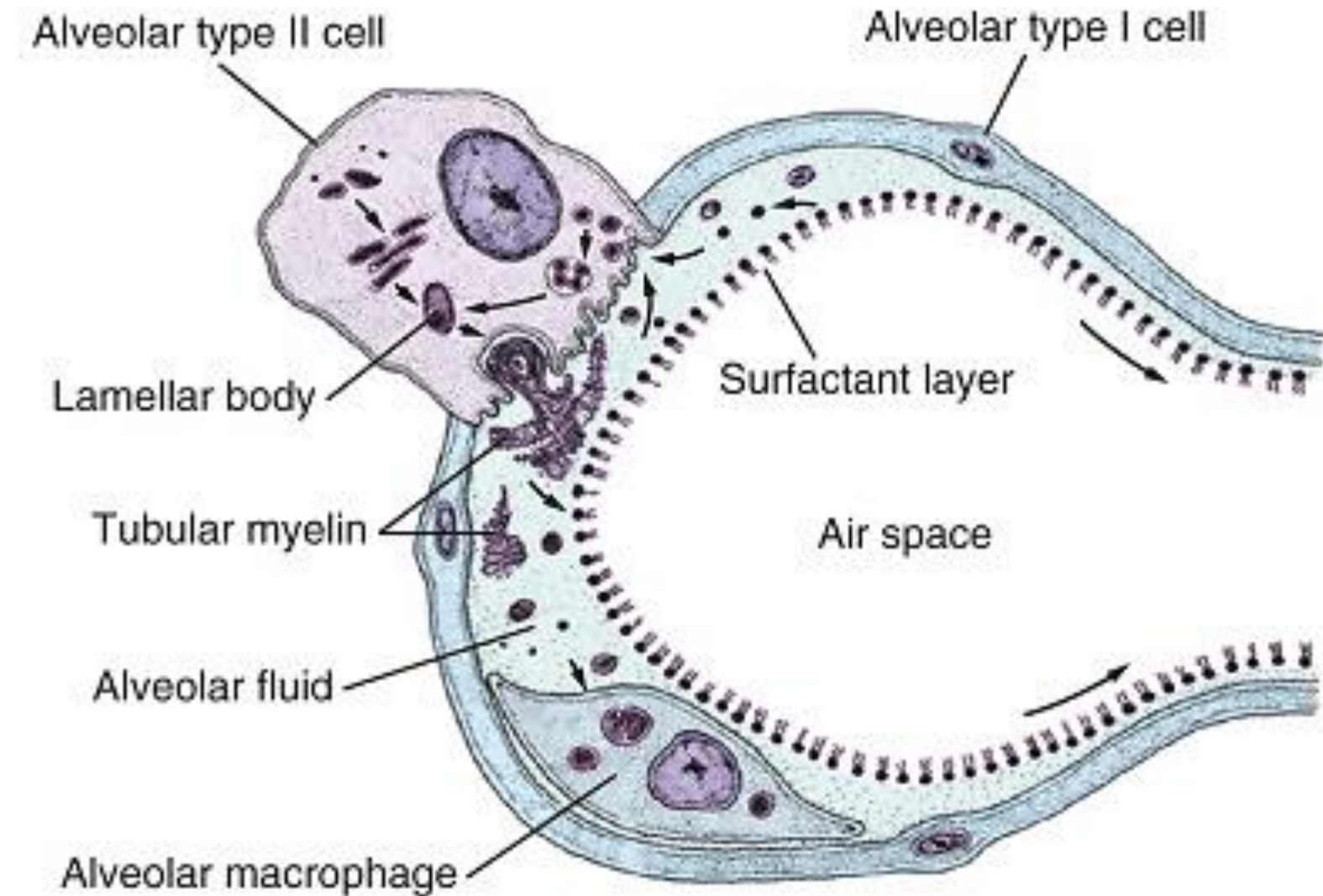



Fibrotic Phase



- Extensive alveolar duct and interstitial fibrosis.
- Emphysema like changes with bullae formation.
- Fibrosis may result into progressive vascular occlusion and pulmonary hypertension.



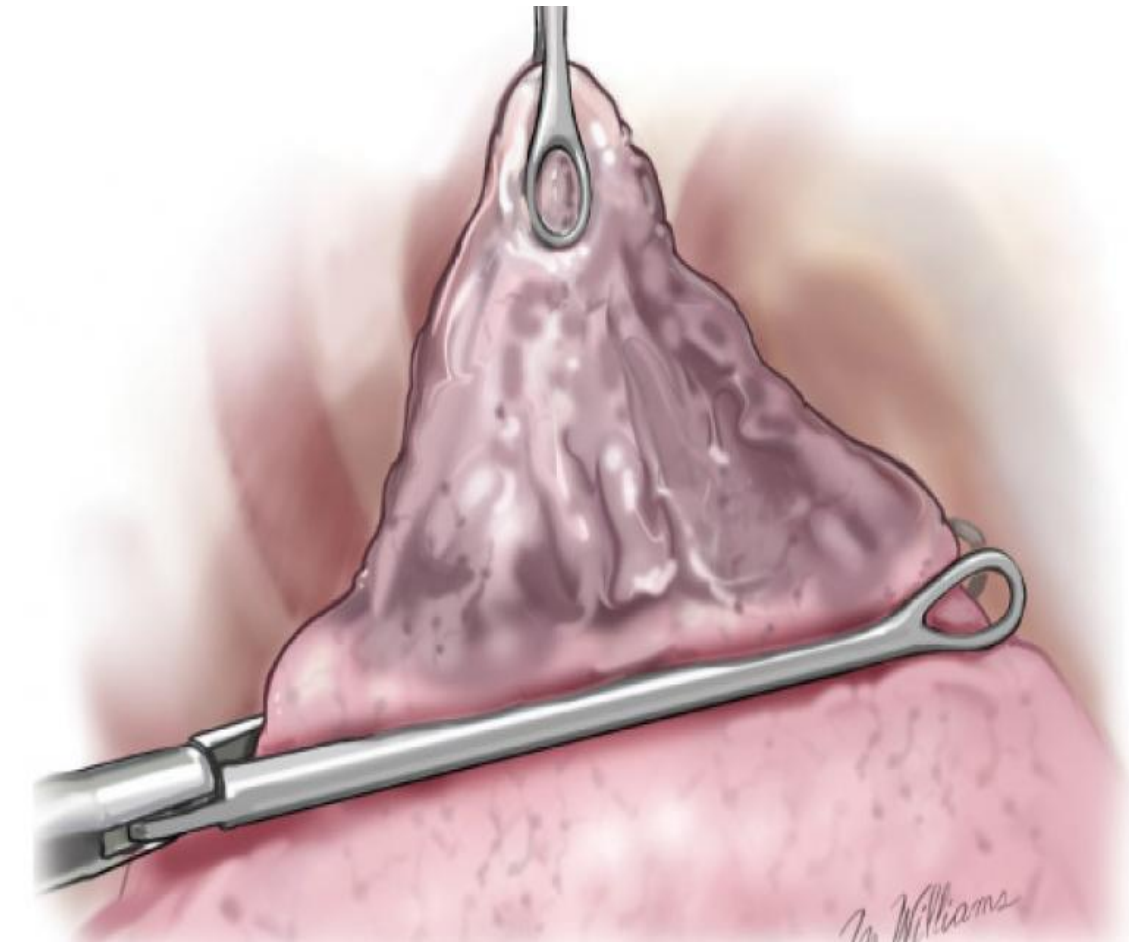

Morphology

- Collapsed alveoli
- Necrosis of alveolar epithelial cells
- Interstitial and intra-alveolar oedema





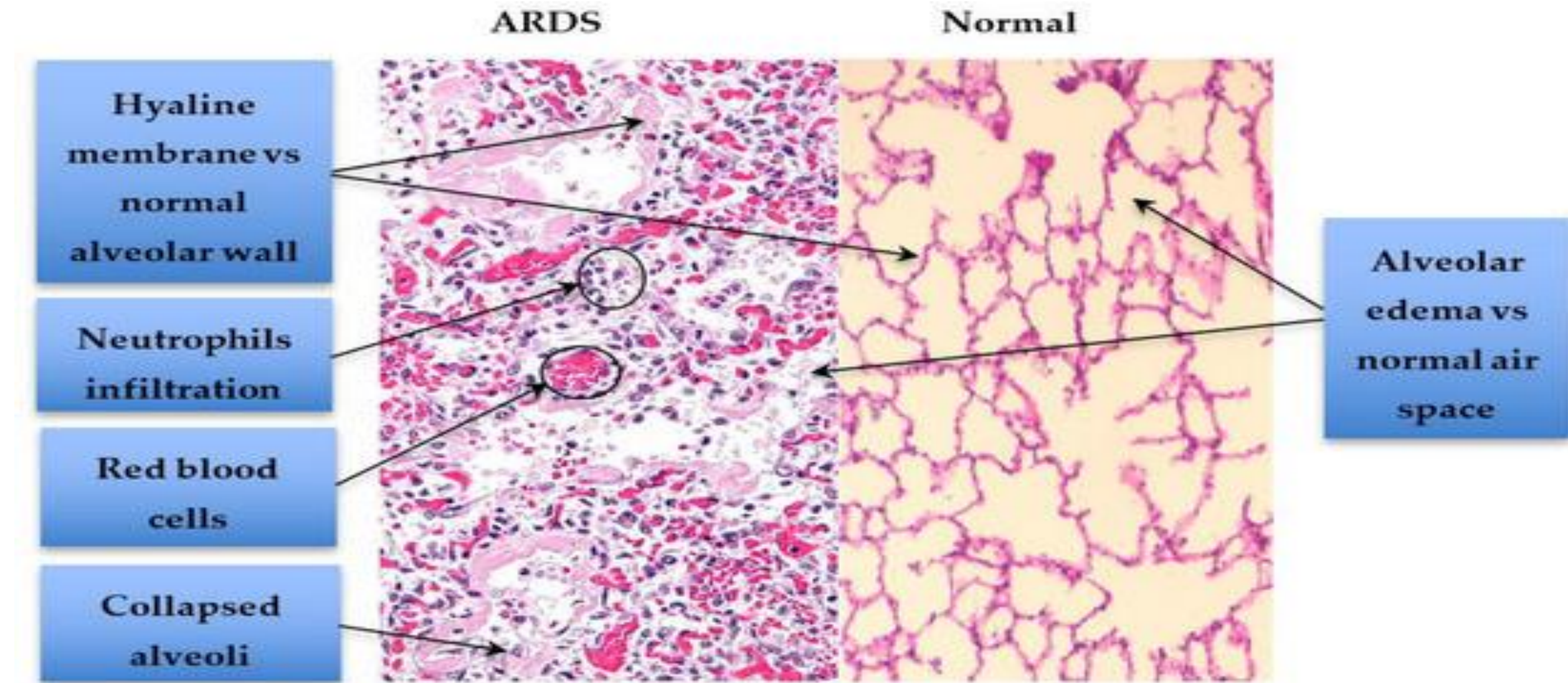

Consequences of ARDS



Death

- High mortality rate
- Stiff lung in adult ARDS fails to respond to oxygen therapy

Resolution

- Milder cases of neonatal ARDS recover with adequate oxygen therapy
- The hyaline membrane is liquefied by the neutrophils and macrophages

Other Sequele - bronchopulmonary dysplasia





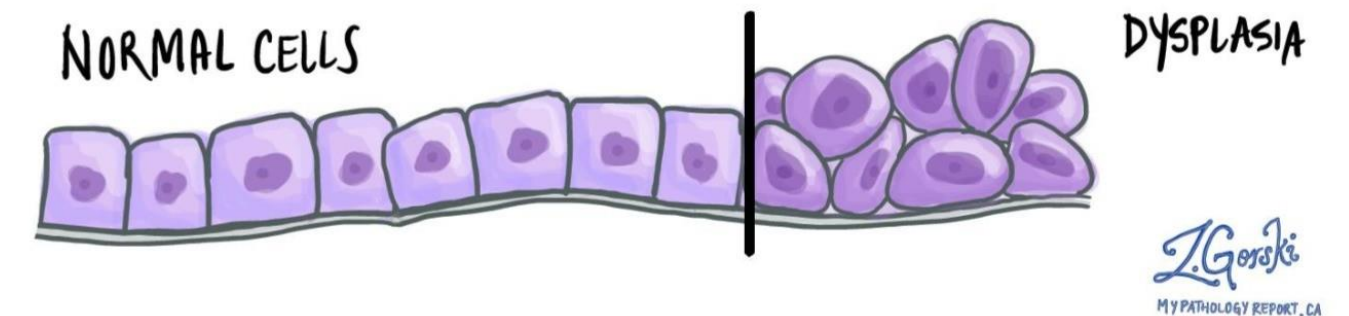



Diagnosis





- Mainly clinical-no specific diagnostic tests
- Laboratory tests
- Diagnostic imaging
- Hemodynamic monitoring
- Bronchoscopy







Lab Tests





- **ABG analysis**
- To exclude cardiogenic pulmonary edema – **Echocardiogram**
- **Hematological**- either leukocytosis or leucopenia

Treatment

- Treat the underlying cause.
- Conservative fluid management.
- Non invasive ventilation.
- Mechanical Ventilation





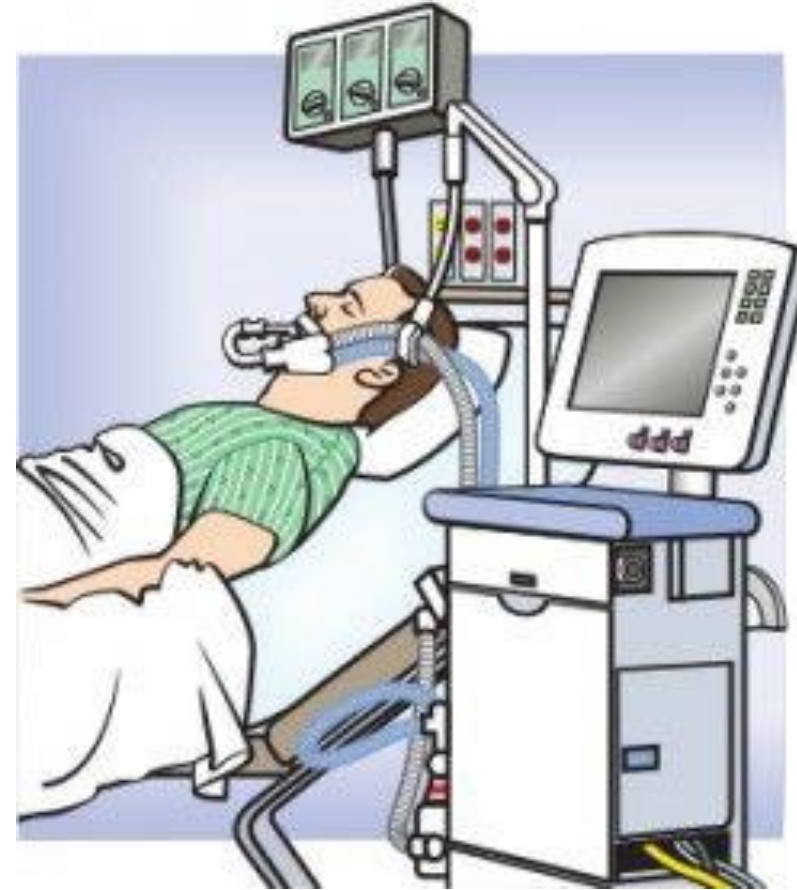

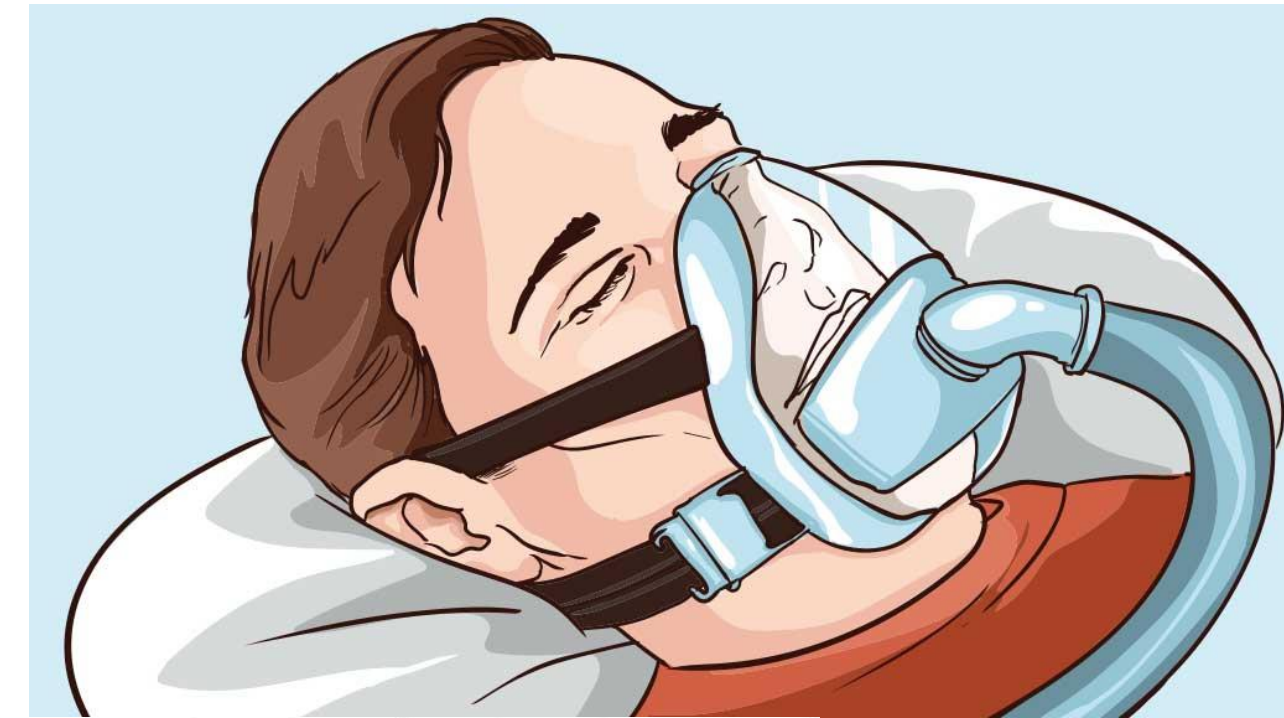

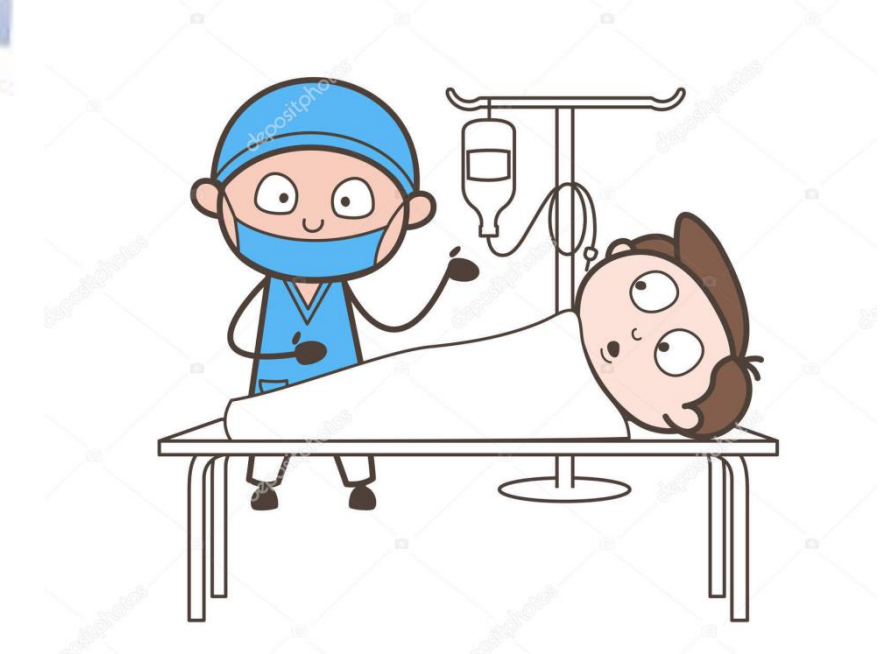



Assessment





- What is ARDS?
- What are the other names of ARDS?
- What are the phases of ARDS?
- What are the morphological changes occurs in lungs?





Thank you



References:

Text book of Pathology – Harsh Mohan

Concise text book of Pathology – Ganga S Pilli