

#### SNS COLLEGE OF ALLIED HEALTH SCIENCES



SNS Kalvi Nagar, Coimbatore - 35 Affiliated to Dr MGR Medical University, Chennai

# DEPARTMENT OF CARDIOPULMONARY PERFUSION CARE

**TECHNOLOGY** 

**COURSE NAME: PATHOLOGY II** 

II YEAR

**UNIT III: PATHOLOGY OF KIDNEY** 

TOPIC 7: PYELONEPHRITIS



### **Pyelonephritis**



#### **Renal Pelvis of Kidney**

- It is the funnel-like dilated part of the ureter in the kidney.
- This structure receives urine from the collecting duct for passage into the ureter

#### **Pyelonephritis**

Inflammation of the parenchyma and lining of renal pelvis of kidney

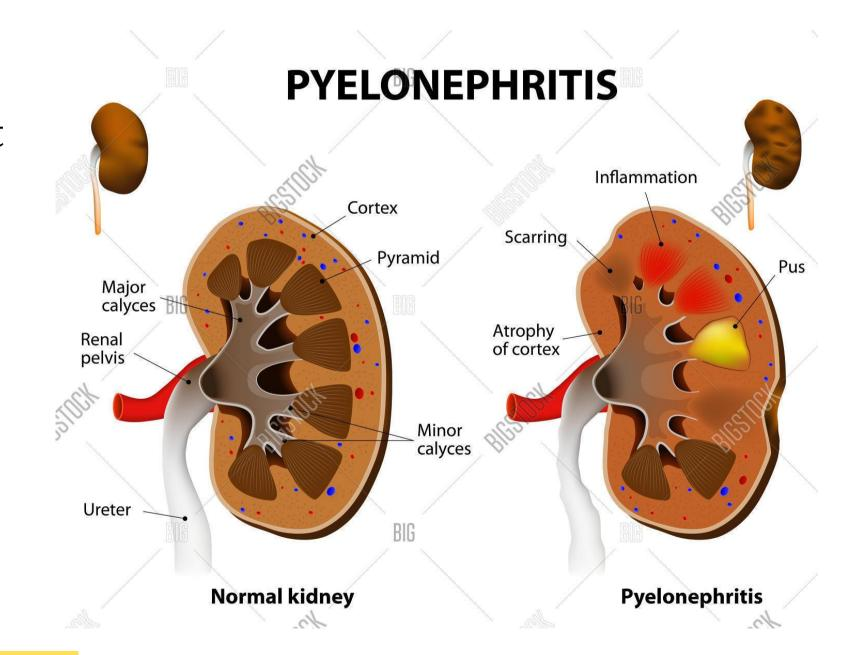



### **Host Factor**



- Female Short Urethra
- Male uncircumcised infant ---- > bacterial colonization inside prepuce and urethra

#### **Catherization**

- DIRECT: Bacteria carried directly into bladder during insertion
- INDIRECT: Facilitation of bacterial access via lumen of catheter
- Loss of neurological control of bladder and sphincter (spina bifida, paraplegia, multiple sclerosis)

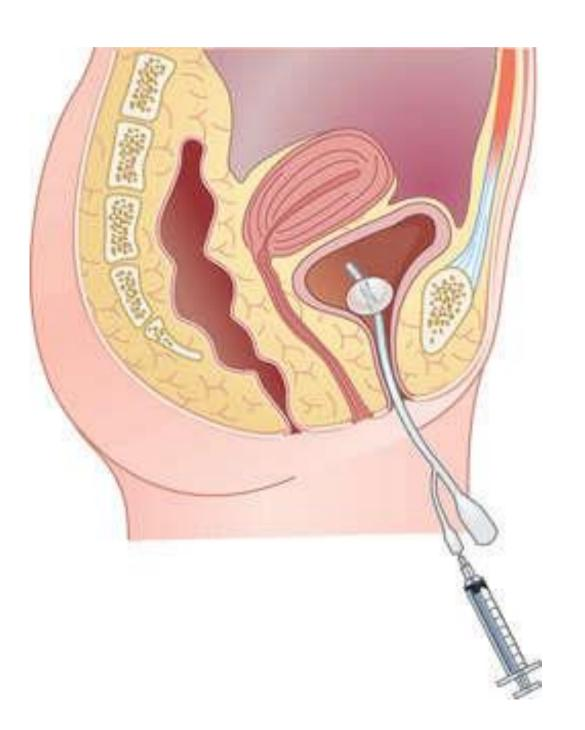



#### **Host Factor**



- Vesicourethral reflux ( urine reflux from bladder to ureter, renal pelvis and parenchyma)
- Normal urine flow disruption (obstruction)
- Incomplete bladder emptying -----> 2-3ml residual urine, leads to infection (ascent of infection) finally leads to pyelonephritis
- Pregnancy
- Prostatic hypertrophy
- Renal calculi
- Tumor
- Stricture
- Diabetes Mellitus ----- > diabetic neuropathy leads to functional abnormality in the bladder

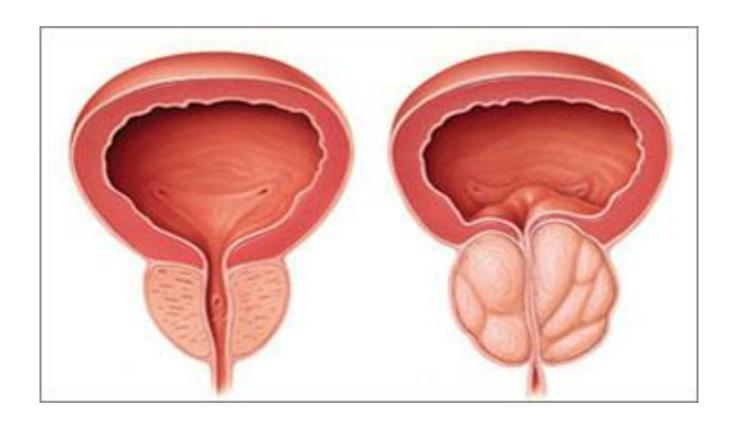



### **Host Factor**



- Genetic background of the host
- Familial disposition to pyelonephritis
- Women with recurrent UTI
- Have had their first UTI before the age of 15 years
- Persistent vaginal colonization

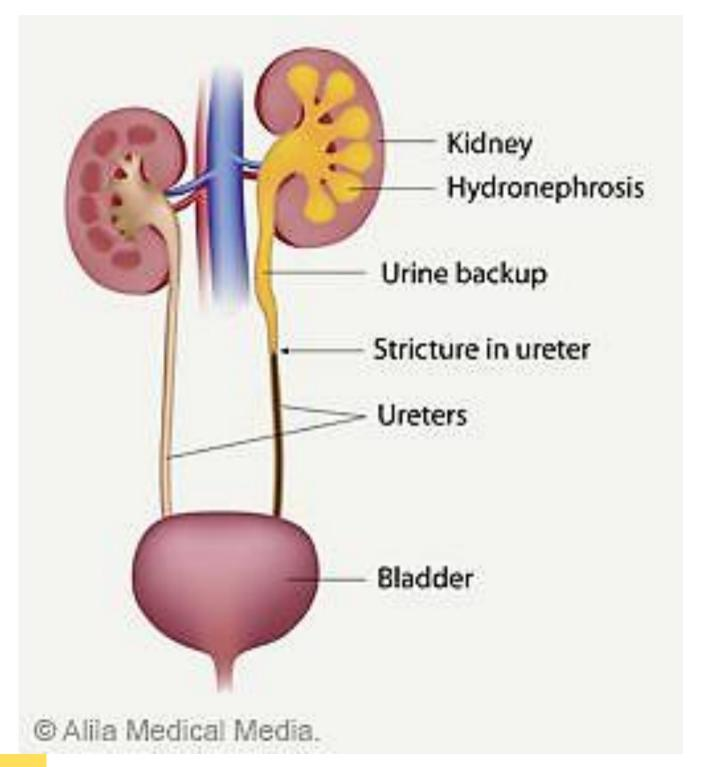



# **Etiology**



 The uropathogens causing Pyelonephritis vary by clinical syndrome but are usually enteric gram-negative rods that have migrated to the urinary tract

#### **Gram negative organism**

• E.coli (common), Citrobacter, klebsiella, enterobacter, proteus pseudomonas aeruginosa

#### **Gram positive organism**

- Staph.saprophyticus, Staph. Epidermidis enterococcus, Corynebacteria and lactobacilli
- Virus Cytomegalovirus, rubella, Mumps and HIV
- Parasite candida spp and histoplasma capsulatum (fungi) & trichomonas vaginalis (protozoa)



### **Pathogenesis**



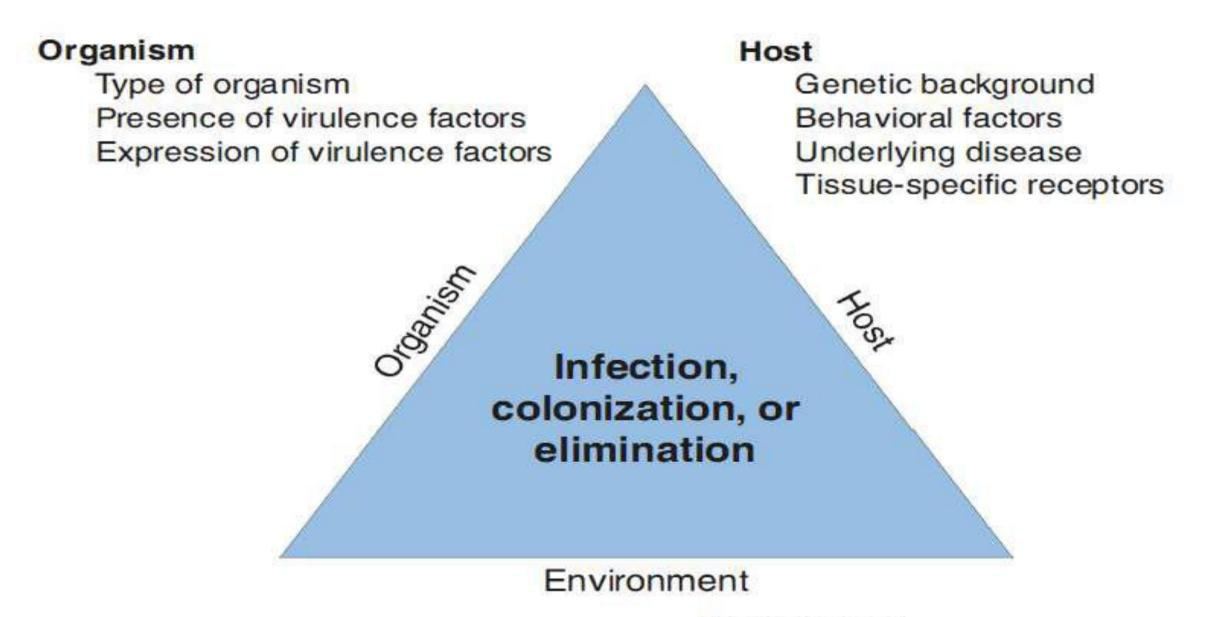

Environment

Vaginal ecology
Anatomy/urinary retention
Medical devices



### **Environmental Pathogenesis**



#### **Vaginal Ecology:**

• Sexual intercourse is associated with an increased risk of vaginal colonization with E. coli

#### **Anatomical And Functional Abnormalities:**

- Urinary stasis or obstruction
- Foreign bodies: stones or urinary catheters
- Vesicoureteral reflux
- Ureteral obstruction secondary to prostatic hypertrophy
- Neurogenic bladder

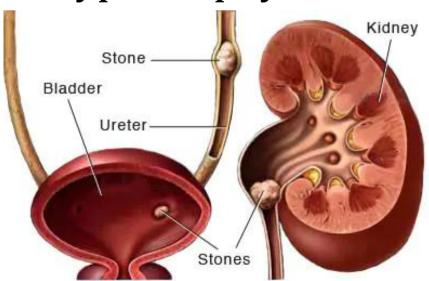



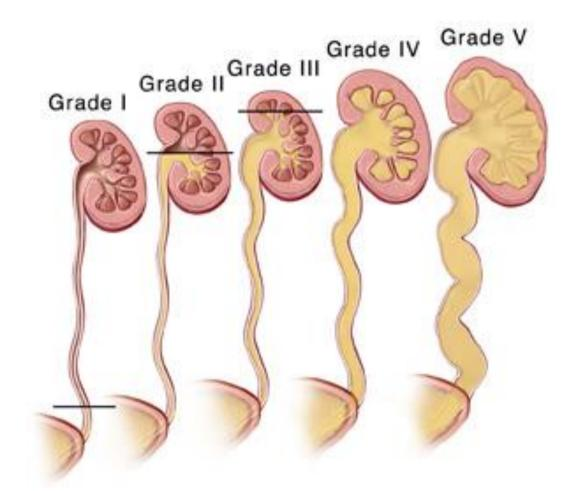



# **Types**



- Acute pyelonephritis is an acute suppurative inflammation of the kidney caused by pyogenic bacteria.
- Chronic pyelonephritis is a chronic tubulointerstitial disease resulting from repeated attacks of inflammation and scarring.
- Tuberculous Pyelonephritis Tuberculosis of the kidney occurs due to haematogenous spread of infection from another site, most often from the lungs.

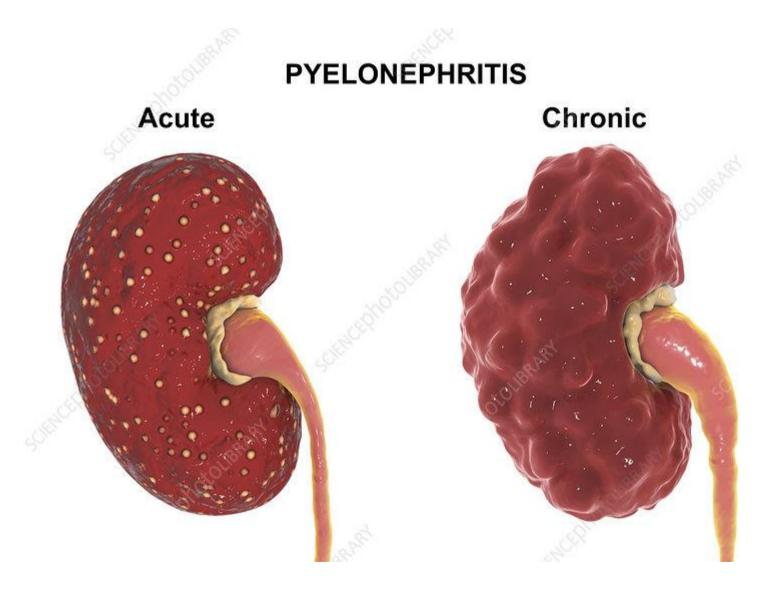



# Acute Pyelonephritis - Morphology



- Acute pyelonephritis show enlarged and swollen kidney that bulges on section.
- The cut surface shows small, **yellow-white abscesses** with a haemorrhagic rim.
- These abscesses may be several millimetres across and are situated mainly in the **cortex**.
- Destruction of the tubules is present
- The acute inflammation may be in the form of large number of neutrophils in the interstitial tissue and bursting into tubules

### Acute Pyelonephritis

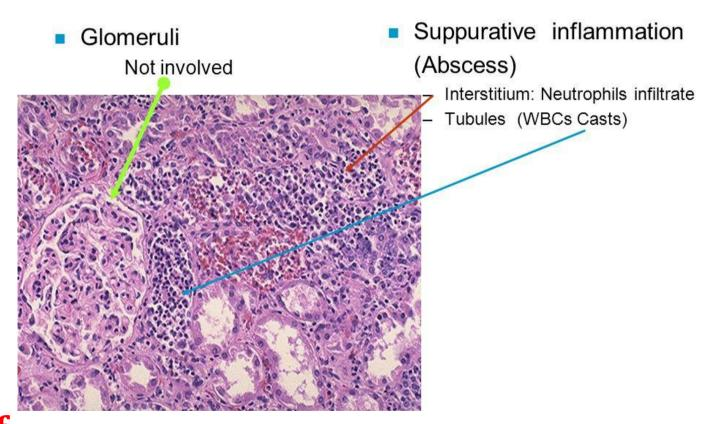



# Acute Pyelonephritis - Clinical Features



- Chills, fever
- Loin pain, lumbar tenderness
- Dysuria and frequency of micturition.
- Urine will show bacteria in excess of 100,000/ml, pus cells
- Pus cell casts in the urinary sediment.

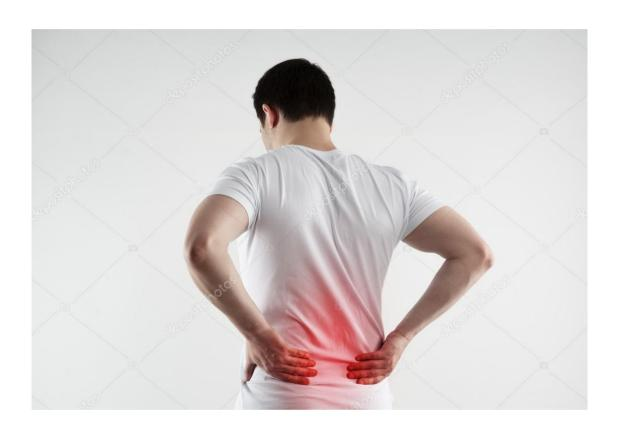



### **Acute Pyelonephritis – Complications**



### Papillary necrosis

- yellow to grey-white, sharply-defined areas with congested border and resemble infarction.
- The pelvis may be dilated.

### **Pyonephrosis**

• The abscesses in the kidney in acute pyelonephritis are extensive, particularly in cases with obstruction.

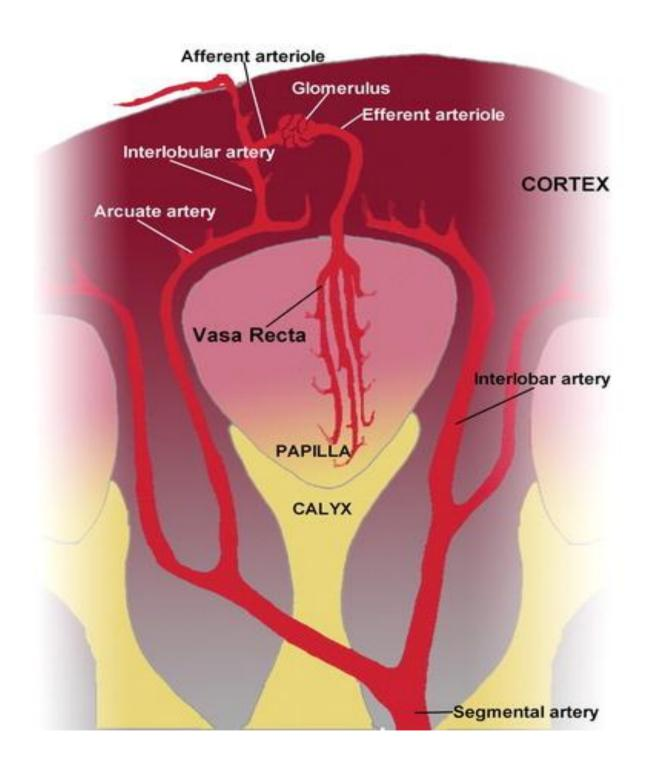



# **Chronic Pyelonephritis - Morphology**



- The surface of the kidney is irregularly scarred; the capsule can be stripped off with difficulty due to adherence to scars.
- These scars are of variable size and show characteristic U-shaped depressions on the cortical surface.
- Xanthogranulomatous pyelonephritis is an uncommon variant characterised by collection of foamy macrophages admixed with other inflammatory cells and giant cells.

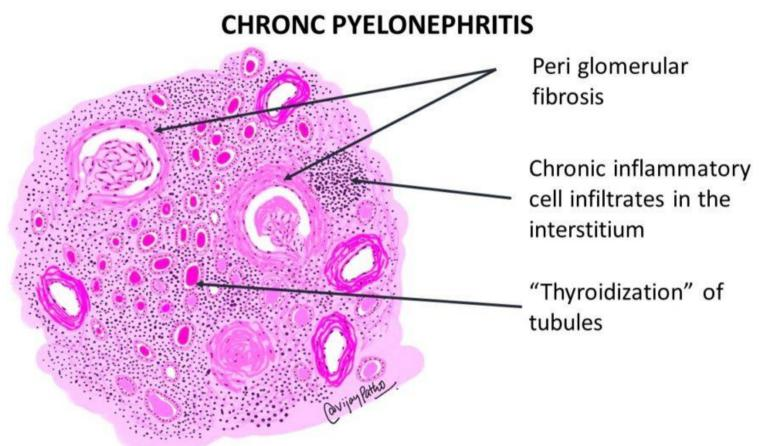



# **Chronic Pyelonephritis - Clinical Features**



- Acute recurrent pyelonephritis with fever, loin pain, lumbar tenderness, dysuria, pyouria, bacteriuria and frequency of micturition.
- Diagnosis is made by intravenous pyelography (IVP)
- Culture of the urine may give positive results
- Longstanding cases of chronic pyelonephritis may develop secondary systemic amyloidosis





# **Tuberculous Pyelonephritis**



 Tuberculosis of the kidney occurs due to haematogenous spread of infection from another site, most often from the lungs.

### Morphology:

• The lesions in tuberculous pyelonephritis are often bilateral, usually involving the medulla with replacement of the papillae by caseous tissue.

#### **Clinical Features:**

• Sterile pyouria, Microscopic haematuria and Mild proteinuria

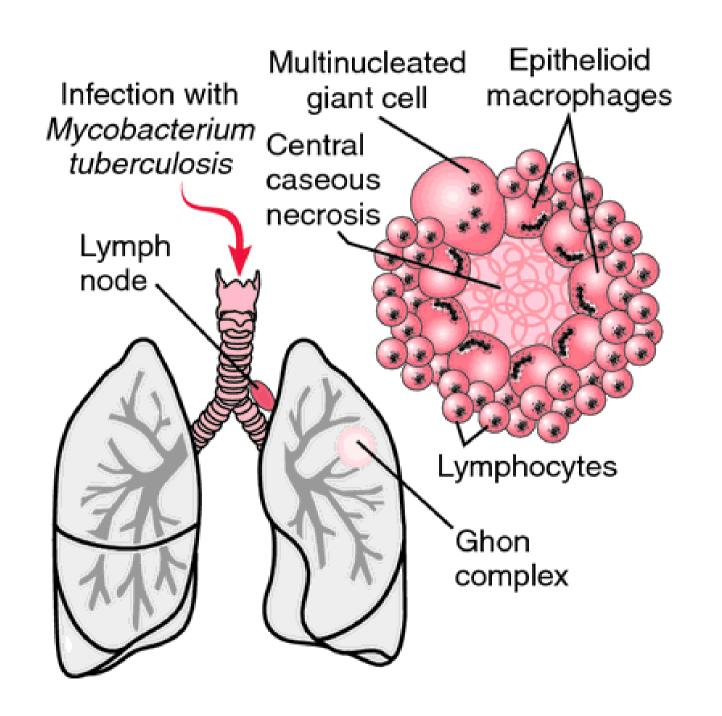



### **Laboratory Diagnosis**



### **The Urine Dipstick Test:**

- Rapid diagnostic test
- Appearance of WBC in urine

#### **Urinalysis:**

WBC in Cast shape due to of pyelonephritis

**Urine Culture** - Straight Catheterization, Foley catheter, Suprapubic Aspiration

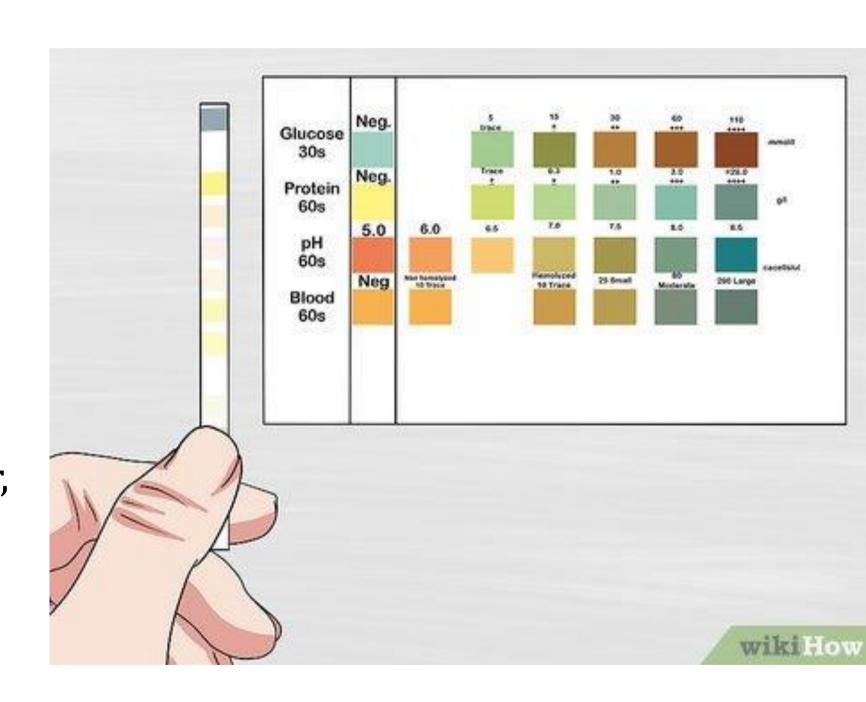



### **Treatment**



- Fluor quinolones the first-line therapy for acute uncomplicated pyelonephritis
- oral ciprofloxacin highly effective for the initial management of pyelonephritis in the outpatient setting
- Combinations of a ß-Lactam (ampicillin-sulbactam) can be used in patients with more complicated histories previous episodes of pyelonephritis or recent urinary tract manipulations

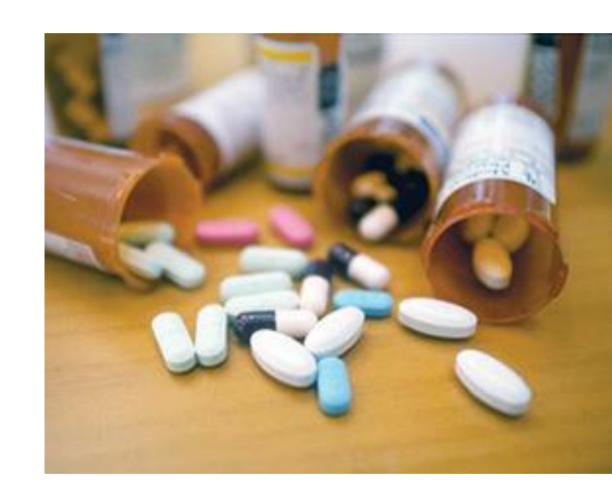



### **THANK YOU**



#### References:

- Text book of Pathology Harsh Mohan
- Textbook of Pathology for Allied Health Sciences, Ramadas Nayak